Pathology of Pancreatic Cysts: From Cytology to Molecular

September 8, 2023

Benjamin J. Swanson, MD, PhD

Associate Professor

Department of Pathology & Microbiology, University of Nebraska Medical Center

Disclosure:

Dr. Swanson owns stock and serves on the Scientific Advisory Board for Cogen Bioscience

Dr. Swanson lectures for the France Foundation/ASCP/ACCC (CME/AMA) on biomarker testing in colorectal carcinoma

Objectives

- Pancreatic Cystic Lesions(PCL)

- Brief Overview
- Classification
  - Pathology (Cytology and Surgical Pathology)
- Molecular
- Multidisciplinary approach

Pancreatic Cystic Lesions

- A common clinical conundrum

Pancreatic cyst prevalence of 2.5%

Increases with age

M=F

Up to 40% of patients age >70 have a PCL

Increased utilization of cross-sectional imaging leading to increased detection of PCL

Am J Gastroenterol, 2013; 108: 1546-1550
Am J Gastroenterol 2010: 105:2079-2084

Pancreatic Cystic Lesions

- A common clinical conundrum
  - Many cysts are indeterminate at detection
  - About 50% of PCLs are mucinous (IPMN or MCN)
  - Many PCLs are benign or are unlikely to become cancer
    - →But some PCLs DO harbor cancer

Pancreatic Cystic Lesions

Common:

- Intraductal papillary mucinous neoplasm (IPMN)
- Mucinous cystic neoplasm(MCN)
- Serous cystadenoma(SCA)
- Pseudocyst

Less common:

- Cystic pancreatic ductal adenocarcinoma
- Solid pseudopapillary neoplasm(SPN)
- Cystic pancreatic neuroendocrine tumor(PNET)

Management

- Treatment decisions
  - MRI
  - Observation with MRCP
  - EUS with aspiration/biopsy
  - Resection
- Multidisciplinary approach
- Pathology:
  - Surgical Pathology: Definitive/Gold Standard: but not useful for pre-surgery decision making
  - Cytology: Obtained from EUS-FNA, low sensitivity but very high specificity
  - Molecular (Next generation sequencing (NGS) of DNA): Emerging technology with ability to be both highly sensitive and specific

American Gastroenterological Association Institute Guideline on the Diagnosis and Management of Asymptomatic Neoplastic Pancreatic Cysts

Management of Asymptomatic Neoplastic Pancreatic Cysts

Clinical Decision Support Tool

Gastroenterology 2015: 148:819-822

IAP/Fukuoka Guidelines for IPMN

Pancreatology 2017 Sep-Oct;17(5):738-753

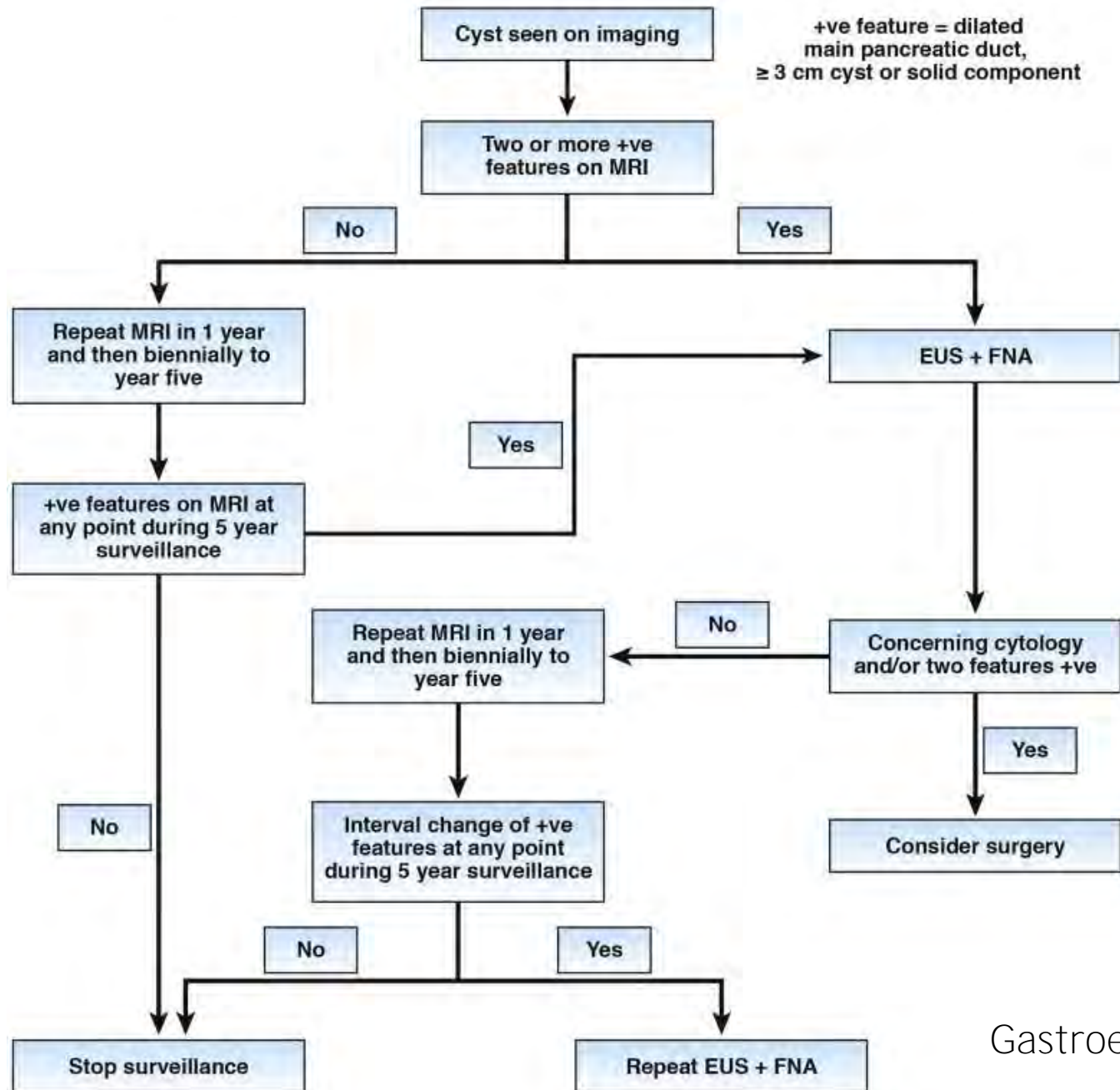

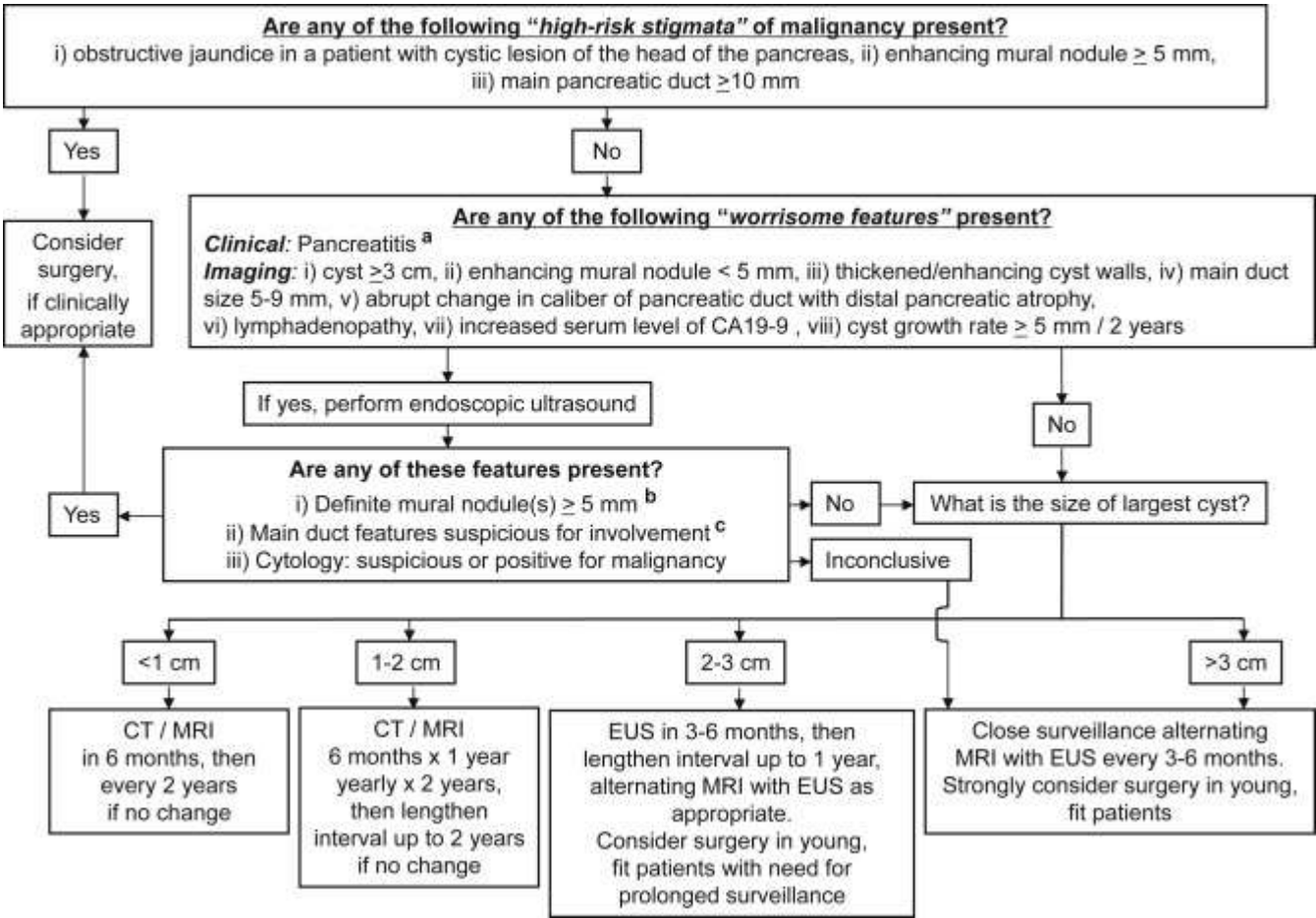

IPMN Cytology

During EUS: Often see mucin coming out of the ampulla of Vater

Cyst fluid analysis: Elevated CEA >192-200 ng/mL

Cytology: thick mucin (fan-like or fern-like), papillary clusters of cells with mucinous epithelium and/or goblet cells

Epithelium isn't always present

When epithelium present, pathologist should try and grade as low or high-grade (but we aren’t very good at this!)

IPMN Cytology Mucin

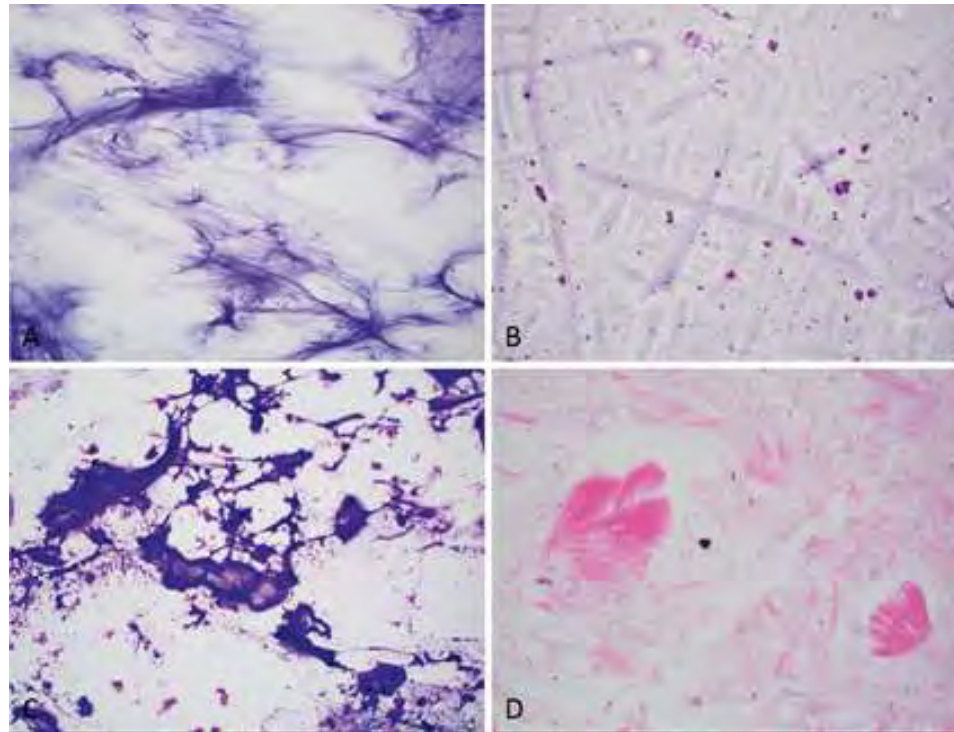

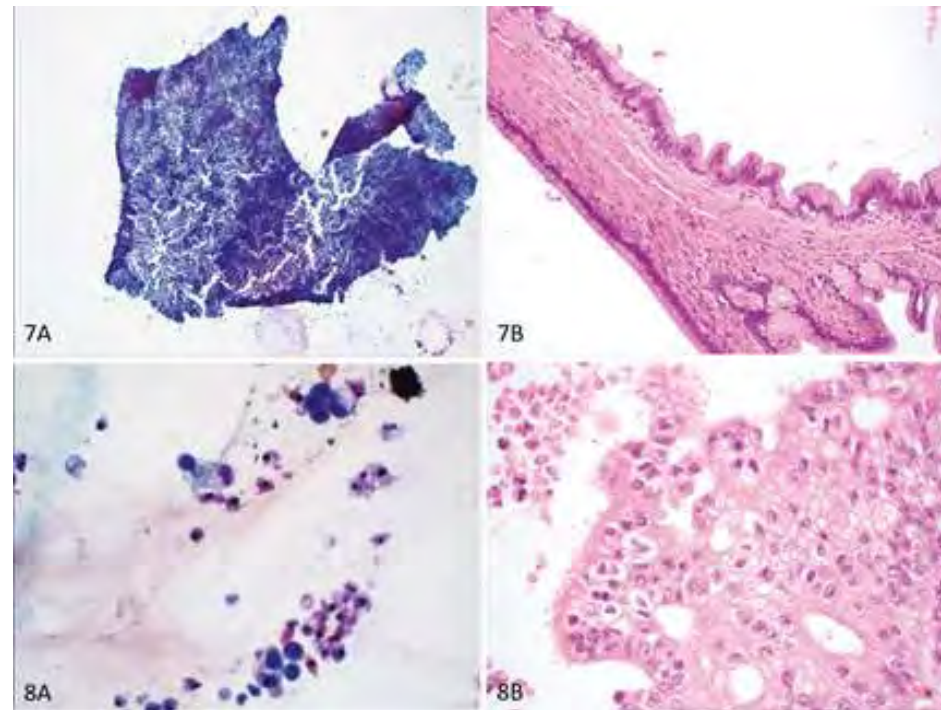

From Abdelkader et al. "Cystic Lesions of the Pancreas: Differential Diagnosis and Cytologic-Histologic Correlation. Arch Pathol Lab Med. 2019;144(1):47-61. doi:10.5858/arpa.2019-0308-RA

IPMN Cytology

From Abdelkader et al. "Cystic Lesions of the Pancreas: Differential Diagnosis and Cytologic-Histologic Correlation. Arch Pathol Lab Med. 2019;144(1):47-61. doi:10.5858/arpa.2019-0308-RA

IPMN
Surgical Pathology

Cyst lined by mucinous epithelium forming papillary structures

4 recognized histologic subtypes: gastric, pancreaticobiliary, intestinal, and oncocytic

Pathologist should grade as low- or high-grade, as well as +/- invasive carcinoma

Side-branch IPMN: more likely to be low-grade dysplasia

Main duct IPMN: more likely to have high-grade dysplasia and invasive carcinoma

Molecular: Often have mutations in *GNAS* and/or *BRAF (Class II or III)*

IPMN Subtypes

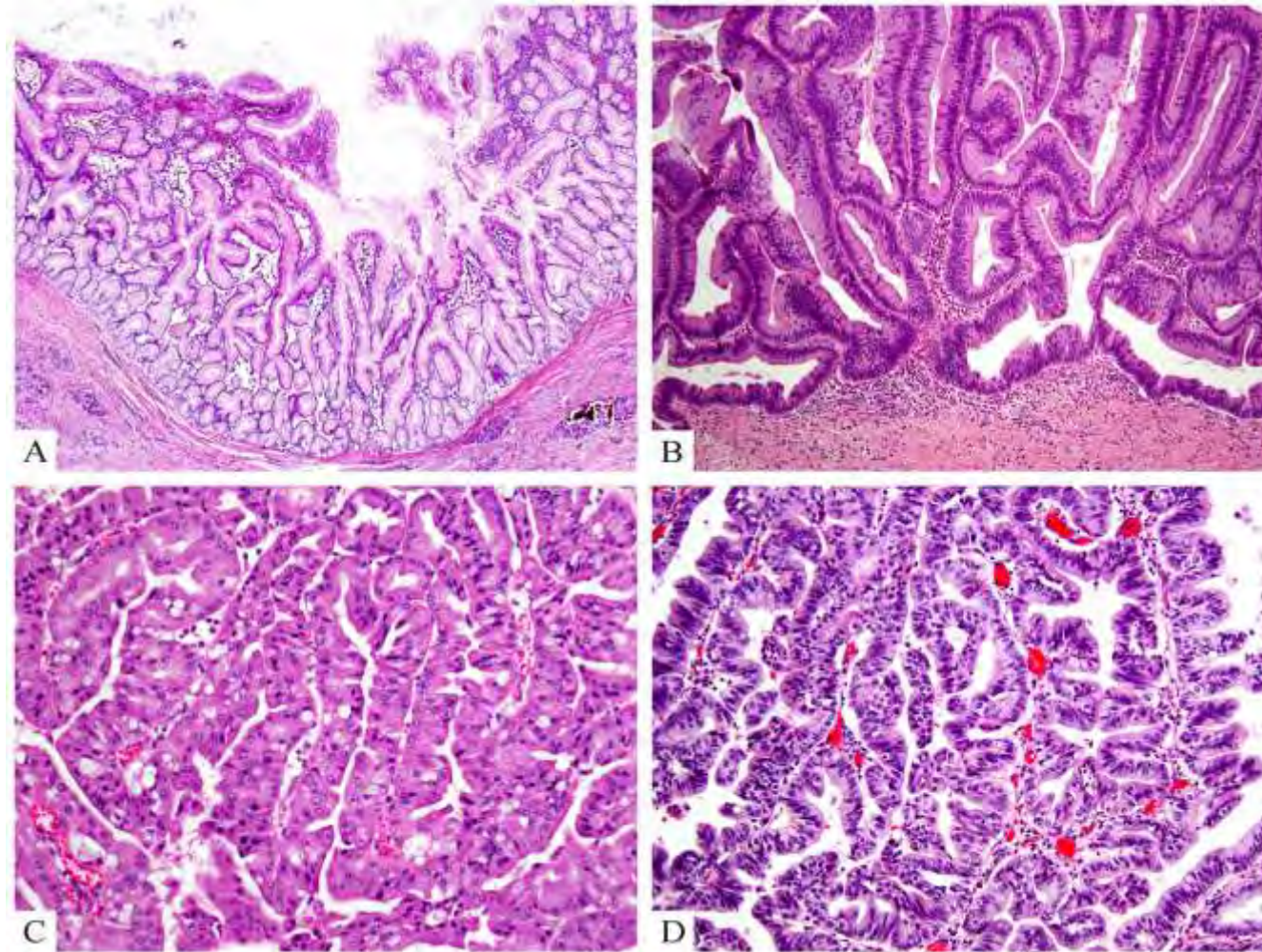

From Adsay et al. "Pathologic Evaluation and Reporting of Intraductal Papillary Mucinous Neoplasms of the Pancreas and Other Tumoral Intraepithelial Neoplasms of Pancreatobiliary Tract: Recommendations of Verona Consensus Meeting."Ann Surg. 2016 Jan;263(1):162-77

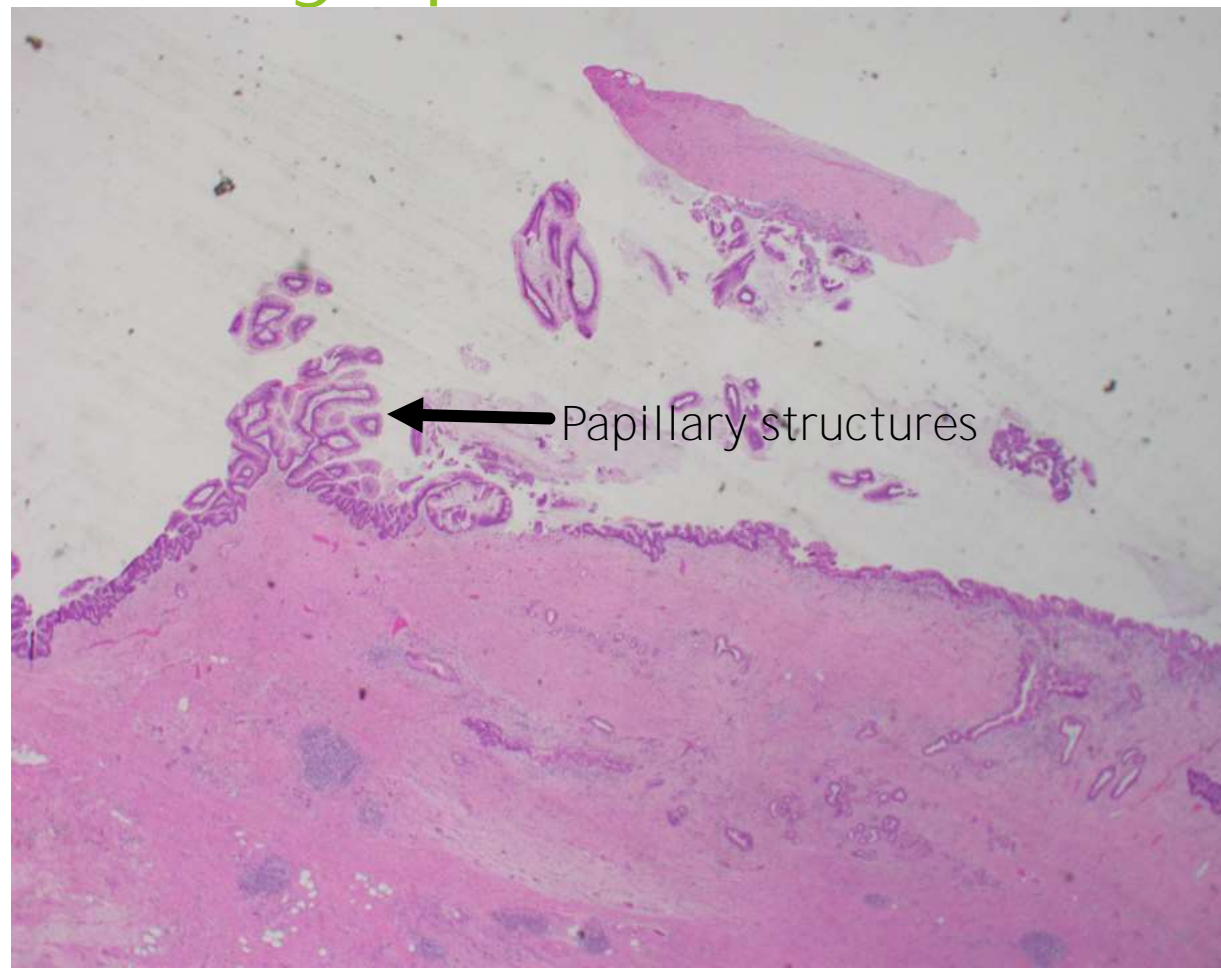

IPMN
Side Branch
Low-Grade Dysplasia

IPMN
Side Branch
Low-Grade Dysplasia

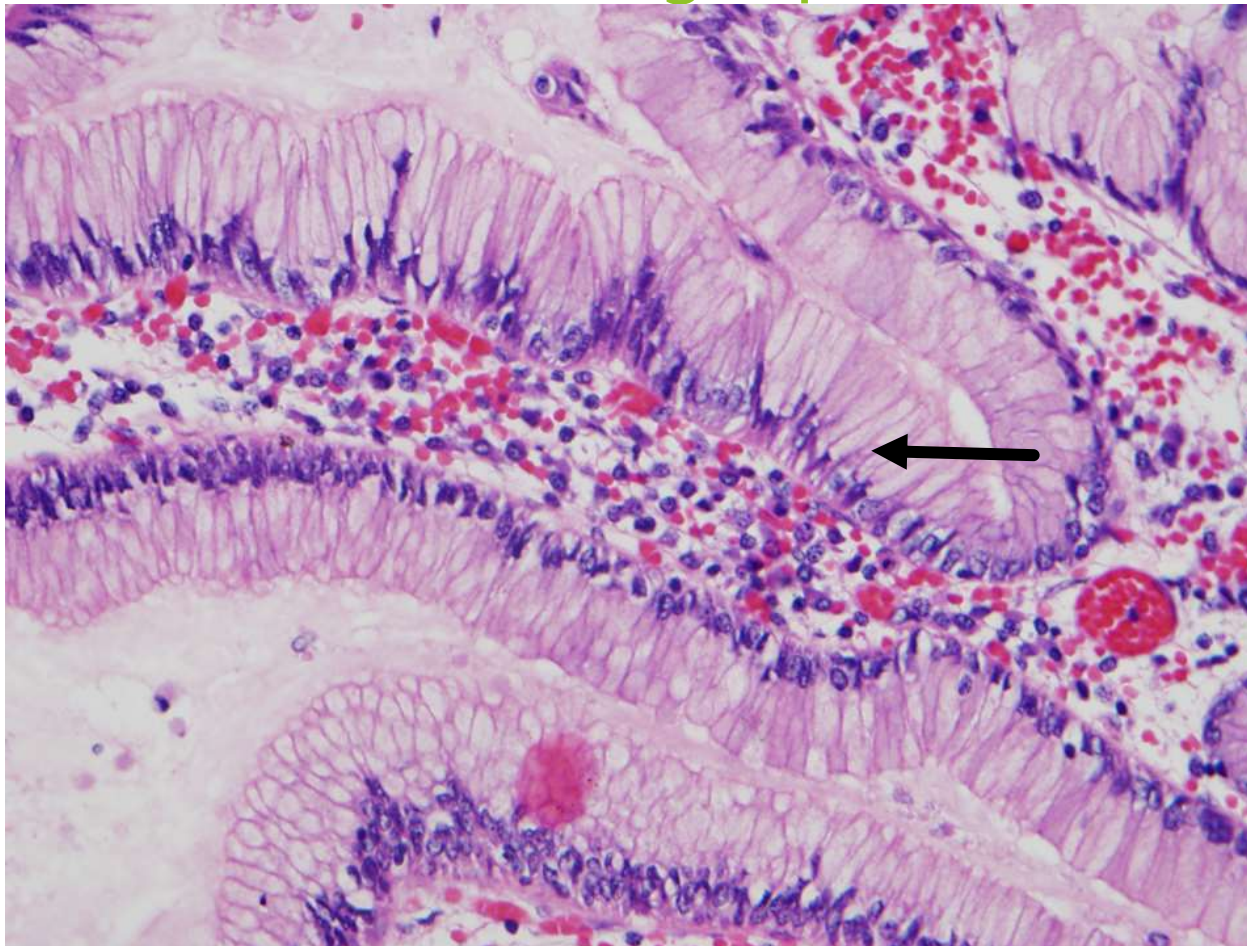

IPMN Main Duct
High-Grade Dysplasia
aka "Advanced Neoplasia"

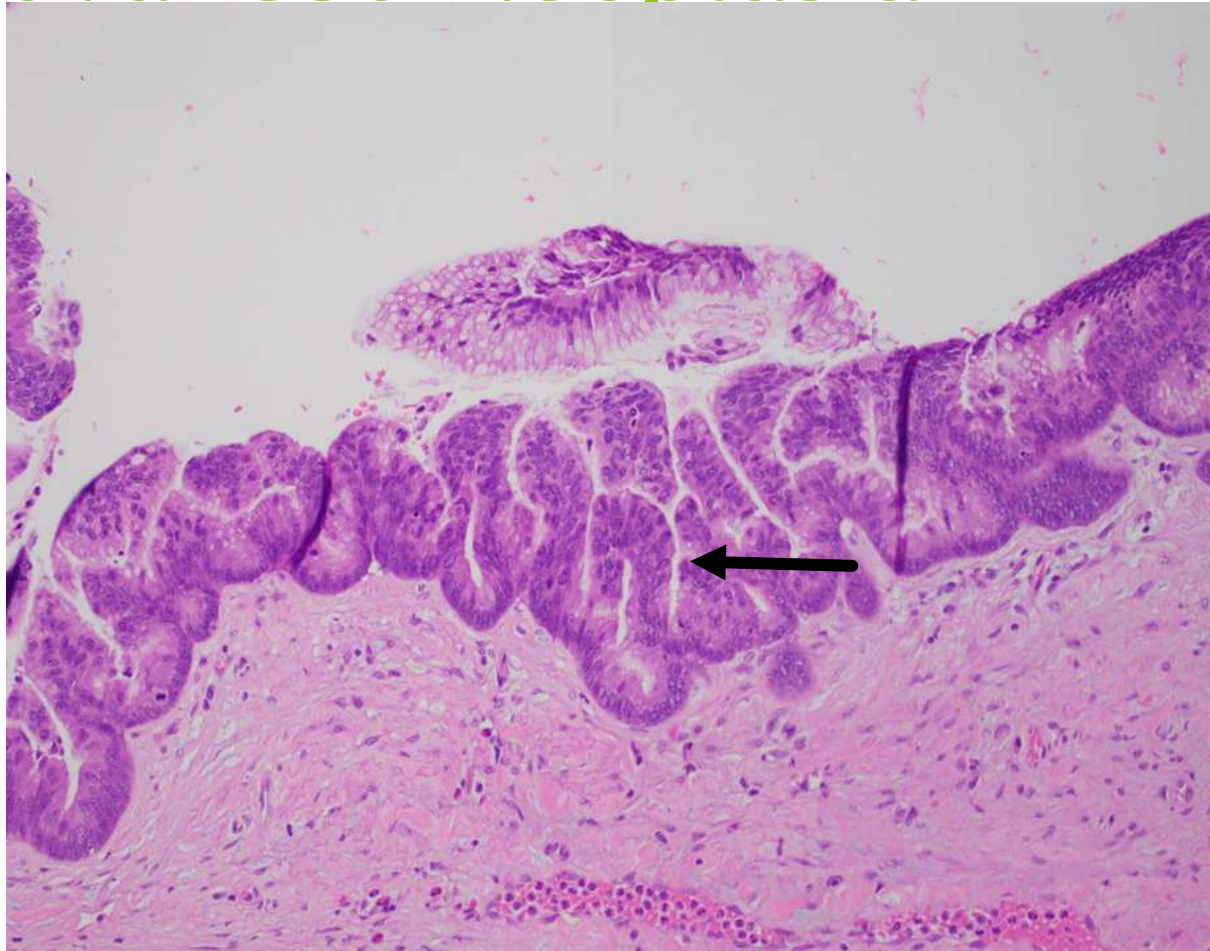

IPMN with Invasive Adenocarcinoma aka **“Advanced Neoplasia”** Surgical Pathology

Grossly identified as a solid nodule in cyst wall

Need to extensively sample IPMN to find cancer

Haphazard growth-low power

Variation in nuclear size

Perineural/perivascular invasion

Desmoplasia

Molecular: Often have mutations in *GNAS* and/or *BRAF*

Advanced neoplasia (HGD or invasive carcinoma): mutations in *TP53*, *SMAD4* and *mTOR*

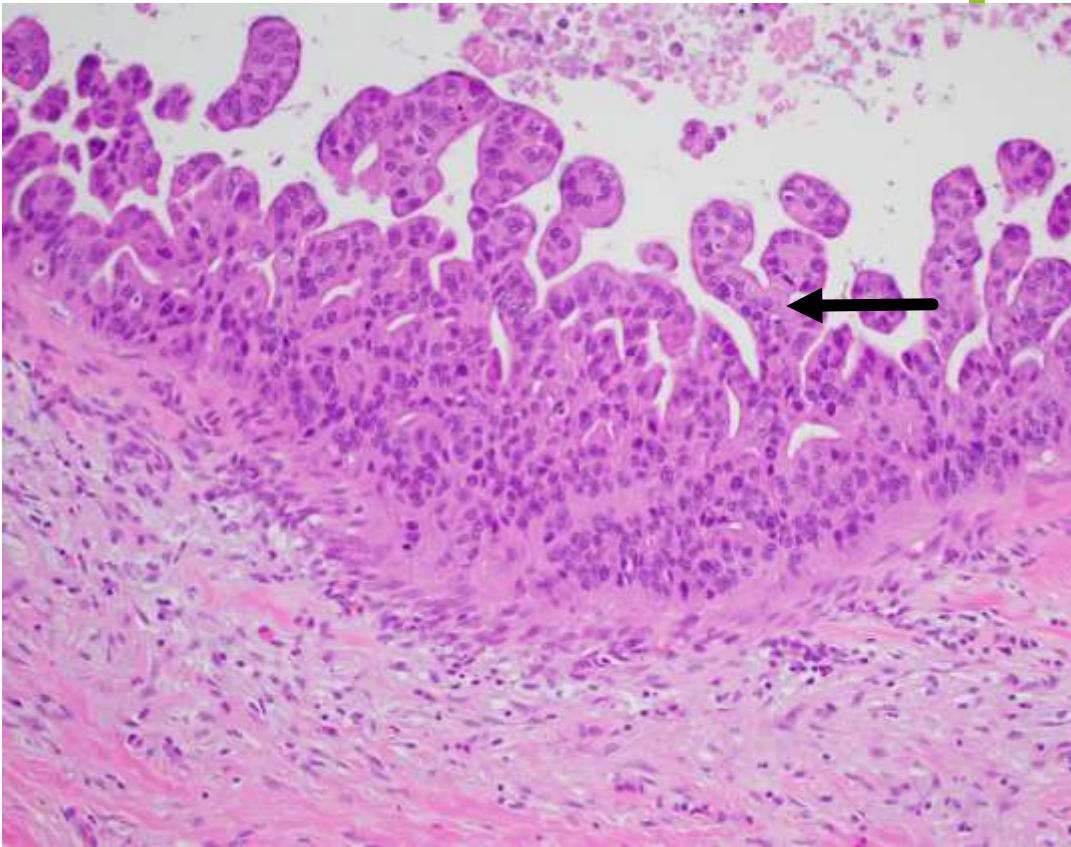

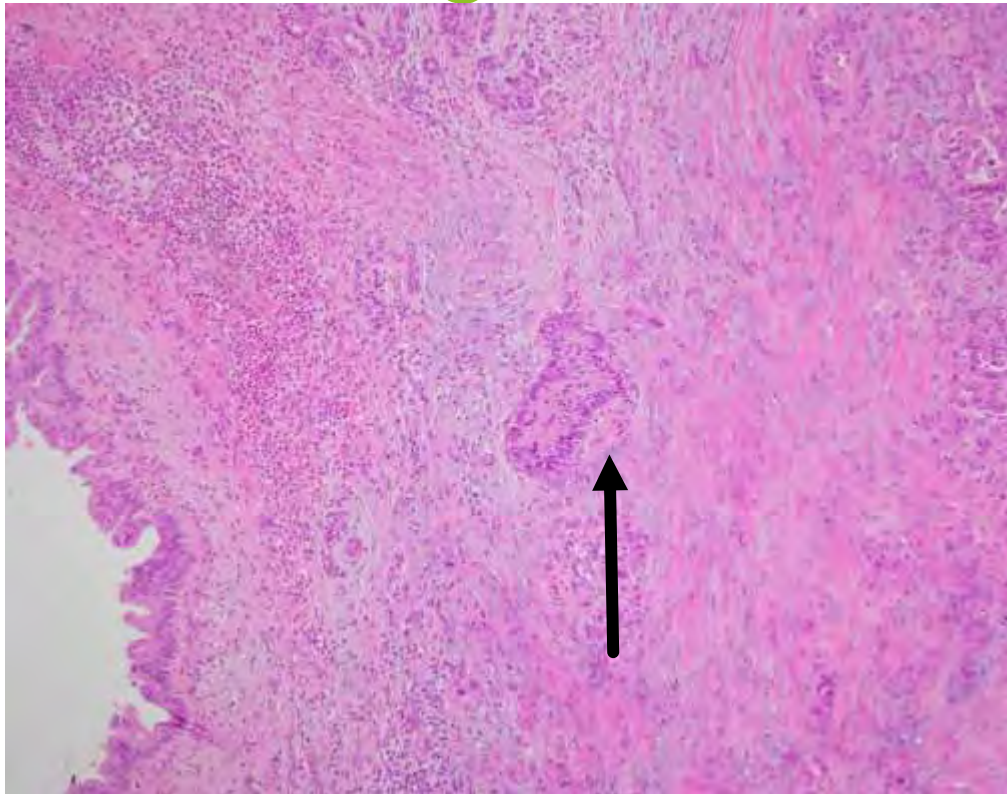

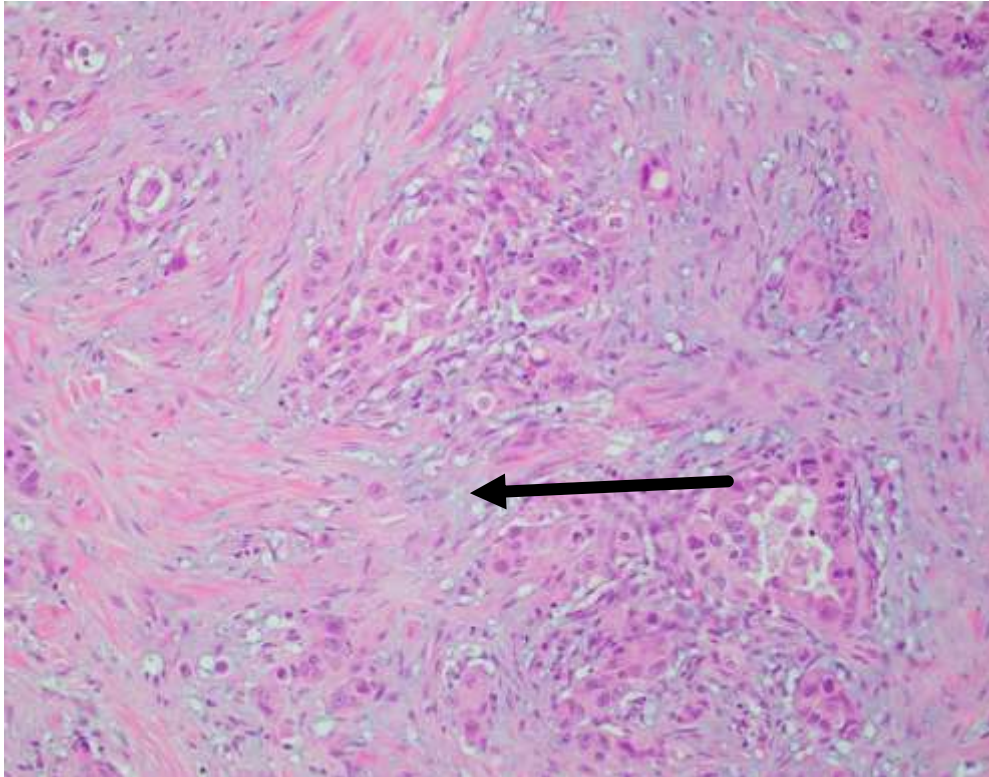

IPMN with Invasive Adenocarcinoma & High Grade Dysplasia **aka "Advanced Neoplasia"**

IPMN with Invasive **Adenocarcinoma "Advanced Neoplasia"**

Haphazard growth

IPMN with Invasive **Adenocarcinoma "Advanced Neoplasia"**

Desmoplasia

IPMN with Invasive Adenocarcinoma Perineural Invasion

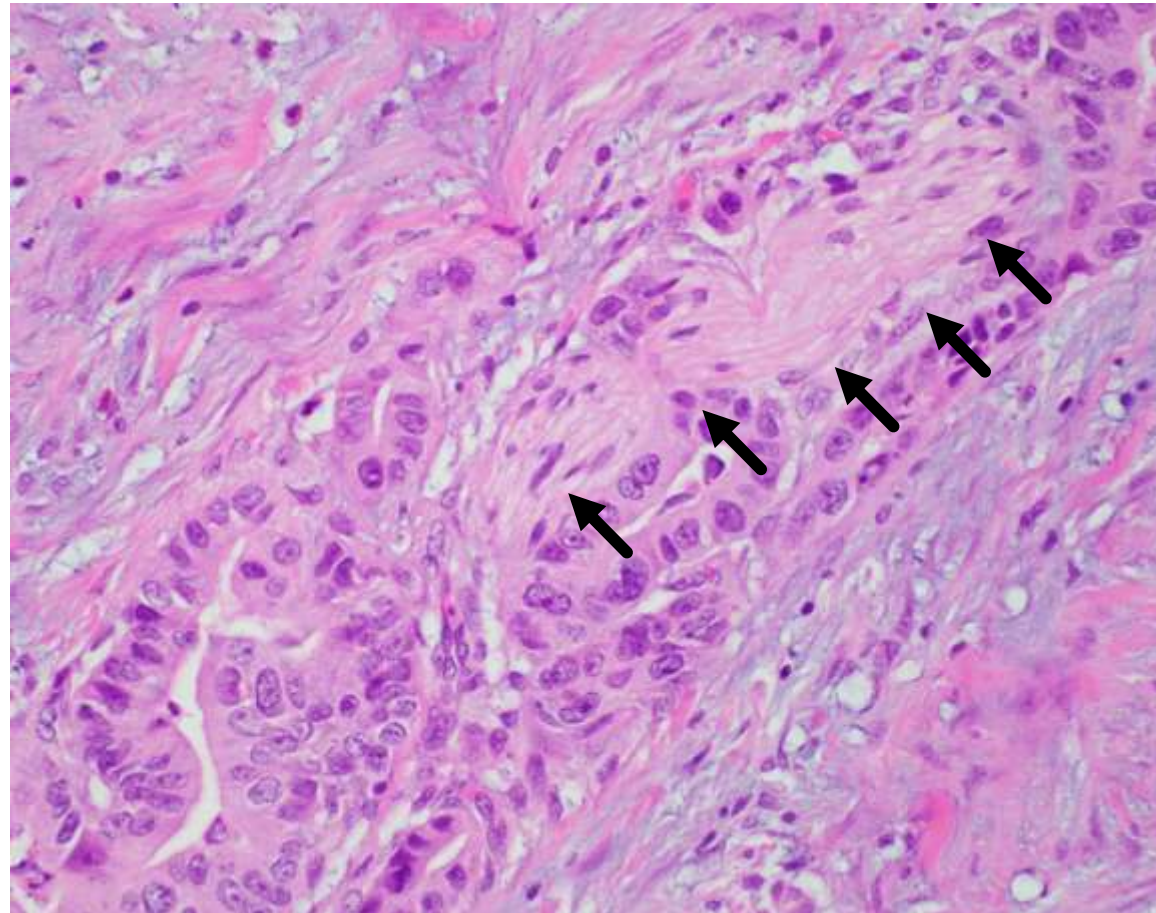

Mucinous Cystic Neoplasm Cytology

Cyst fluid analysis: CEA >192-200 ng/mL

Cytology: Low-grade MCN: Bland mucin cells arranged in a honeycomb arrangement;

High-grade: more complex architecture,more prominent nucleoli

Mucinous Cystic Neoplasm Cytology

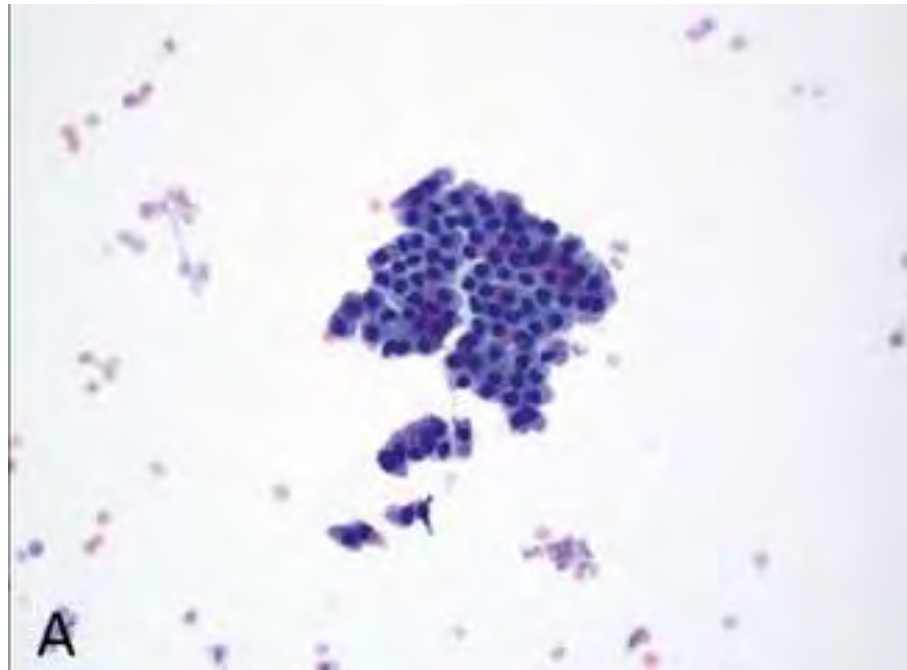

From Abdelkader et al. "Cystic Lesions of the Pancreas: Differential Diagnosis and Cytologic-Histologic Correlation. Arch Pathol Lab Med. 2019;144(1):47-61.

Mucinous Cystic Neoplasm Surgical Pathology

Gross exam: Cyst does not communicate with pancreatic duct

Lined by mucinous epithelium

Epithelium graded as low or high-grade dysplasia

Invasive carcinoma must be excluded: sampling

Must have ovarian-type stroma: ER +, PR +, CD10 +, etc.

Some areas of the wall may be fibrotic/hyalinized

Molecular: Mutations in *KRAS* (*MAPK*)

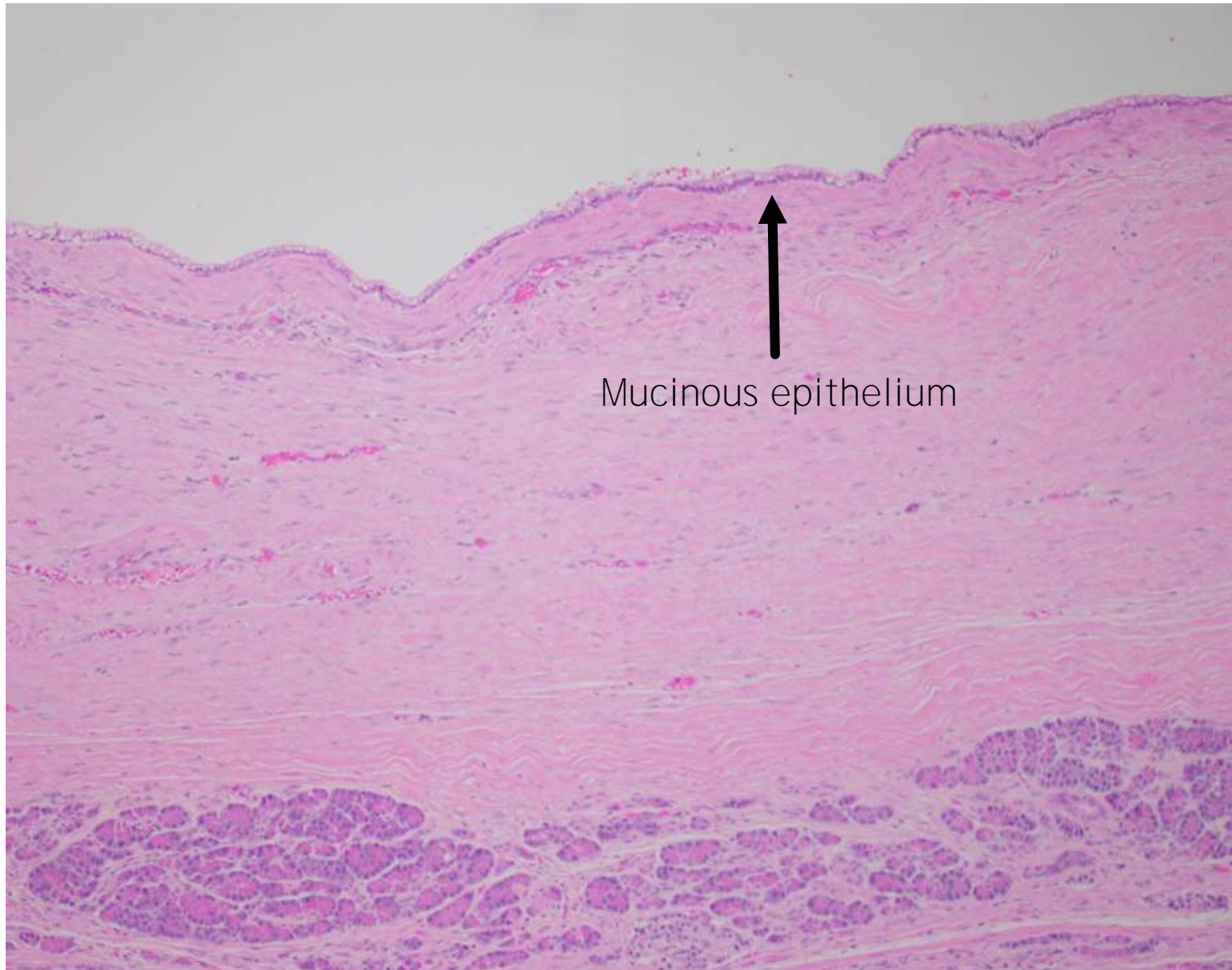

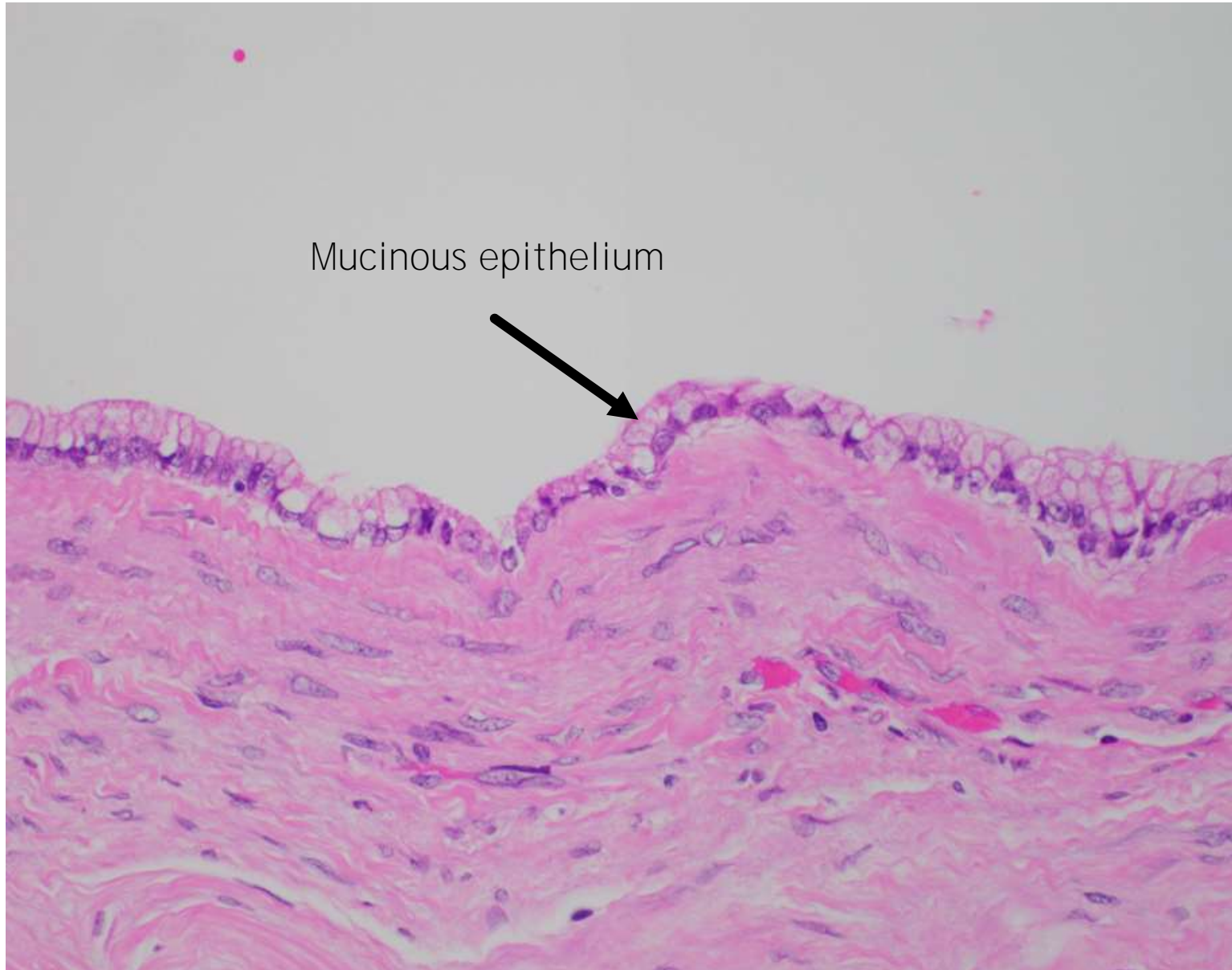

Mucinous Cystic Neoplasm

Mucinous Cystic Neoplasm

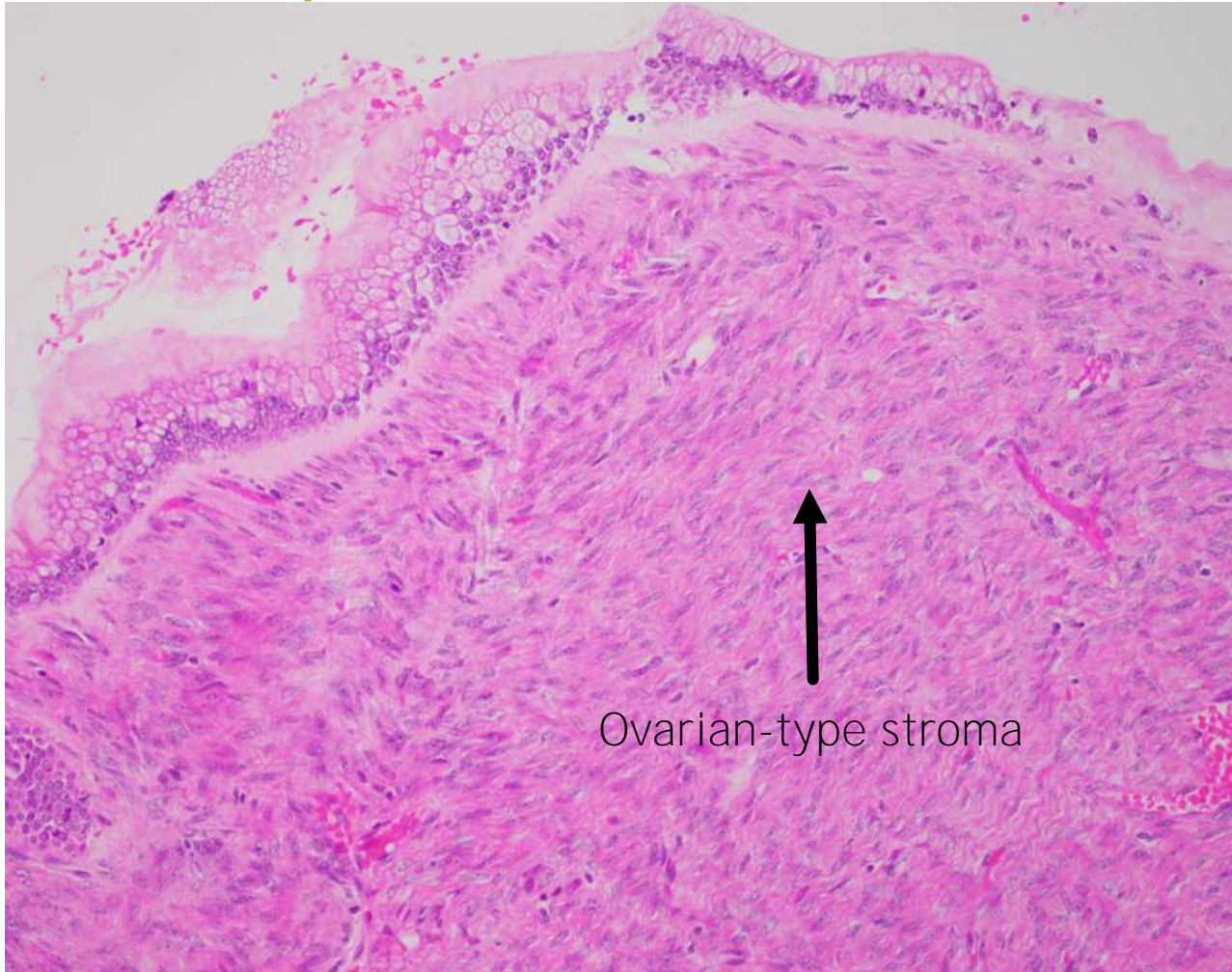

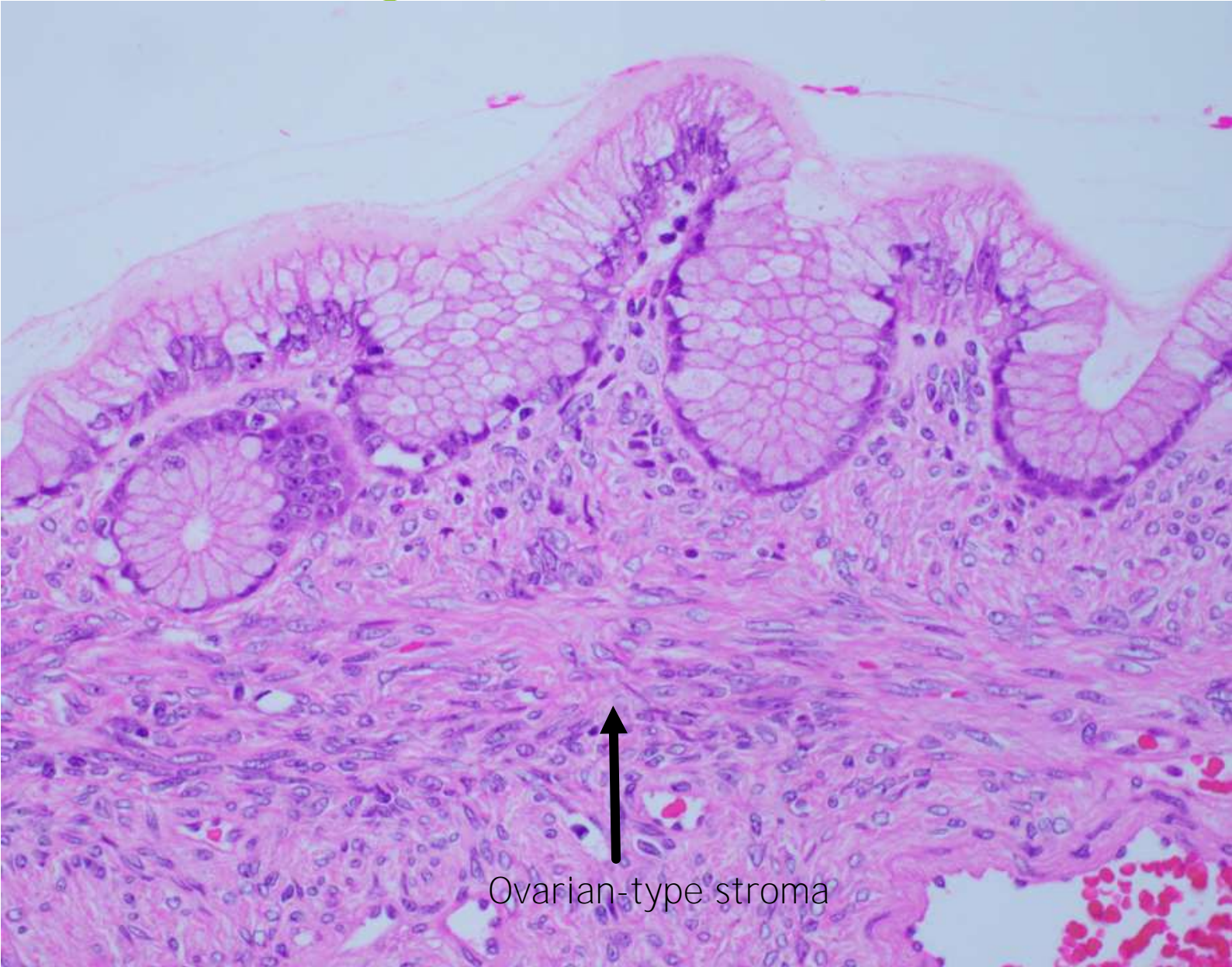

Mucinous Cystic Neoplasm

Mucinous Cystic Neoplasm

Mucinous Cystic Neoplasm Progesterone Receptor

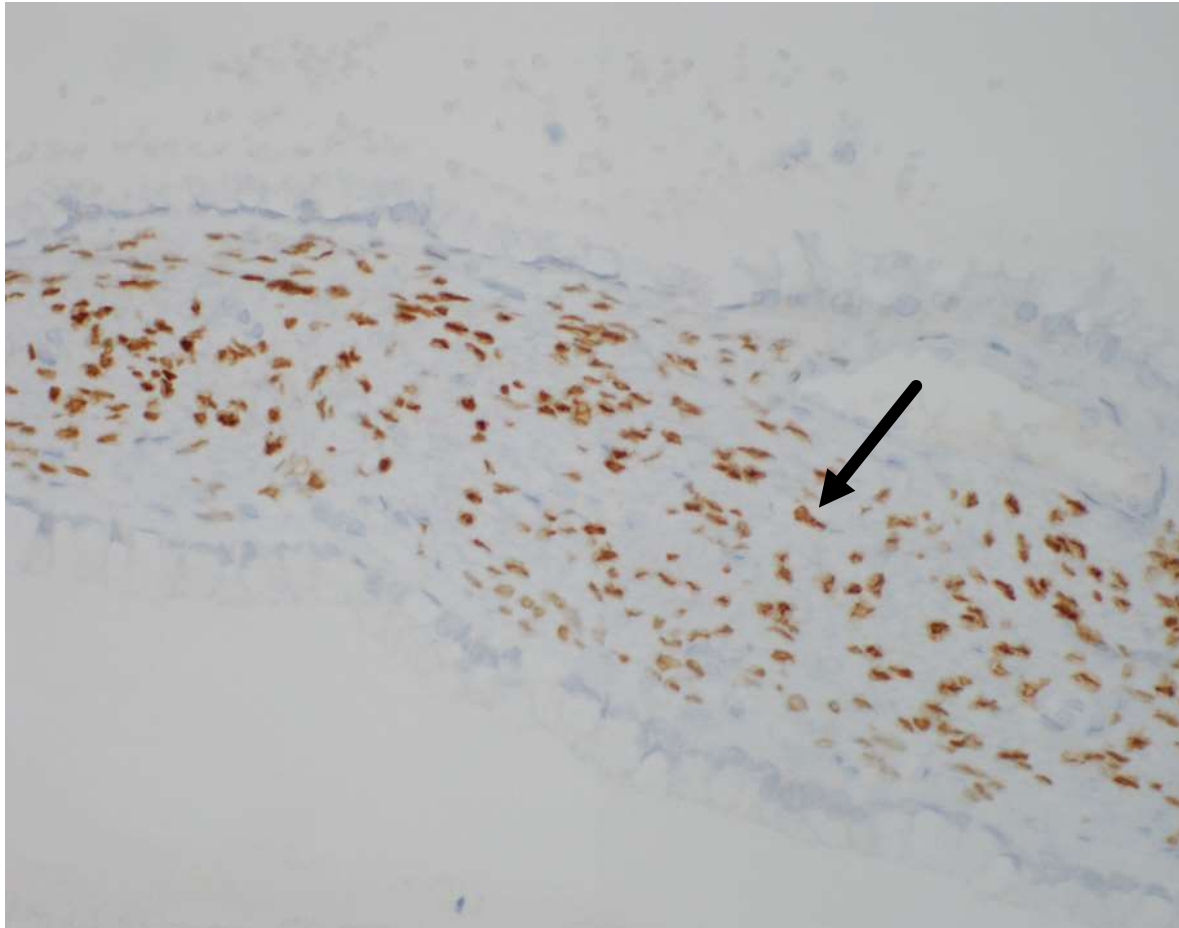

Serous Cystadenoma Cytology

EUS-FNA cytology is often paucicellular with blood and hemosiderin-laden macrophages

Fluid analysis: Low-viscosity clear fluid, low CEA levels

When cells are present, they should be non-mucinous, small, and lack nucleoli

Serous Cystadenoma Cytology

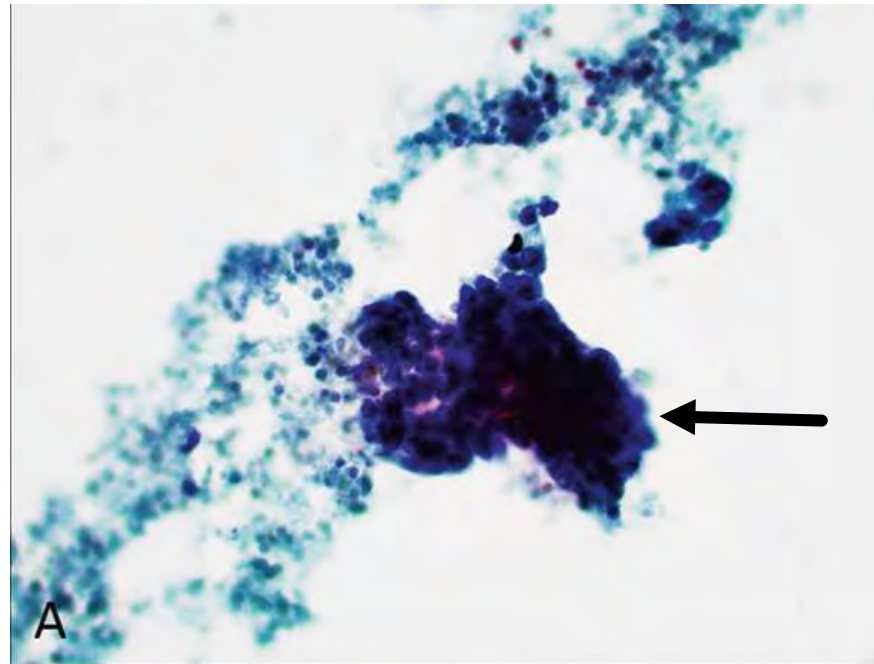

From Abdelkader et al. "Cystic Lesions of the Pancreas: Differential Diagnosis and Cytologic-Histologic Correlation. Arch Pathol Lab Med. 2019;144(1):47-61.

Serous Cystadenoma Surgical Pathology

Gross exam: Fibrosis with central scar

May be microcystic or oligocystic

Epithelium lined by bland cuboidal epithelium

Cells contain glycogen: PAS positive, diastase sensitive

Molecular: Mutations in *VHL*

Serous Cystadenoma Microcystic

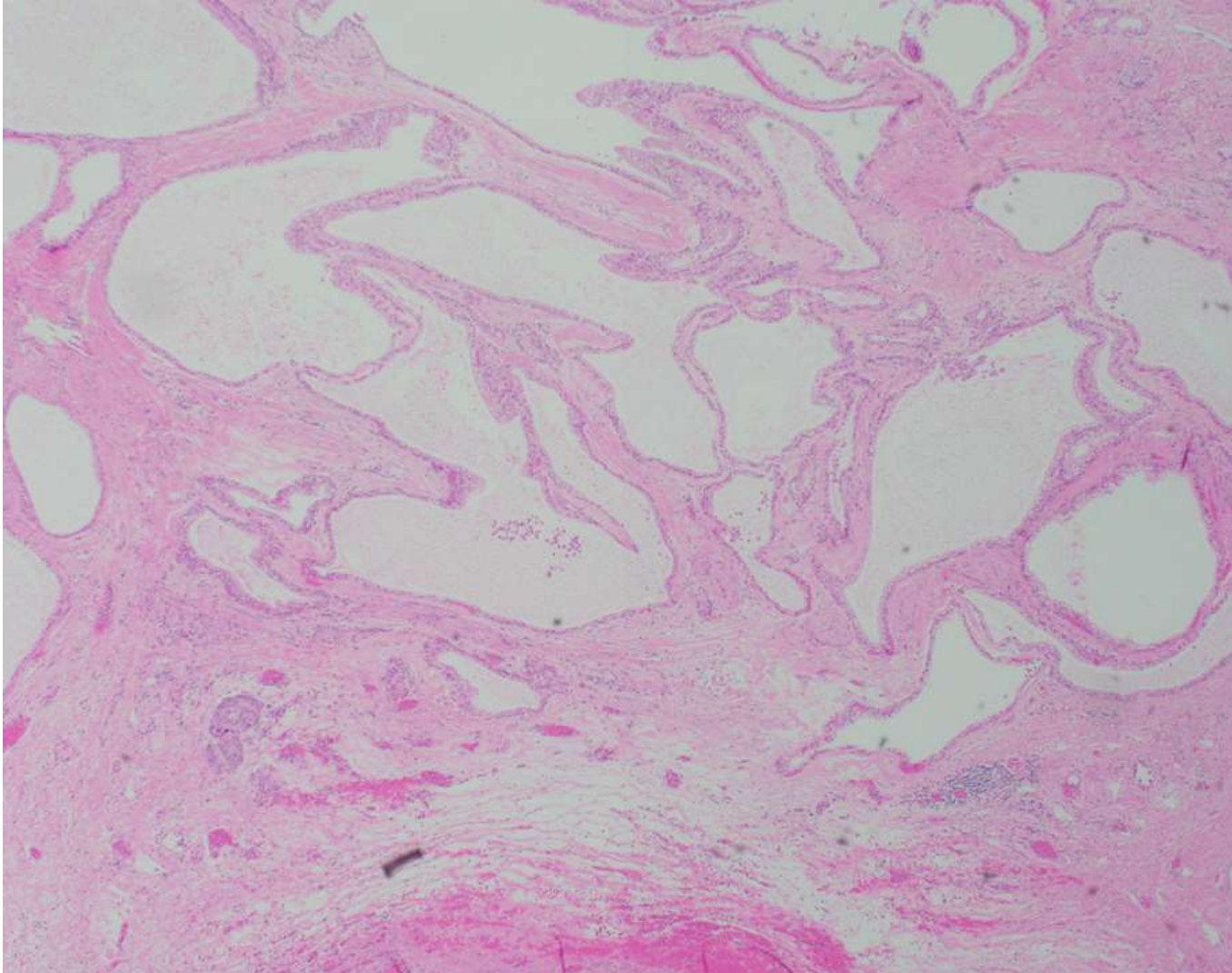

Serous Cystadenoma Oligocystic

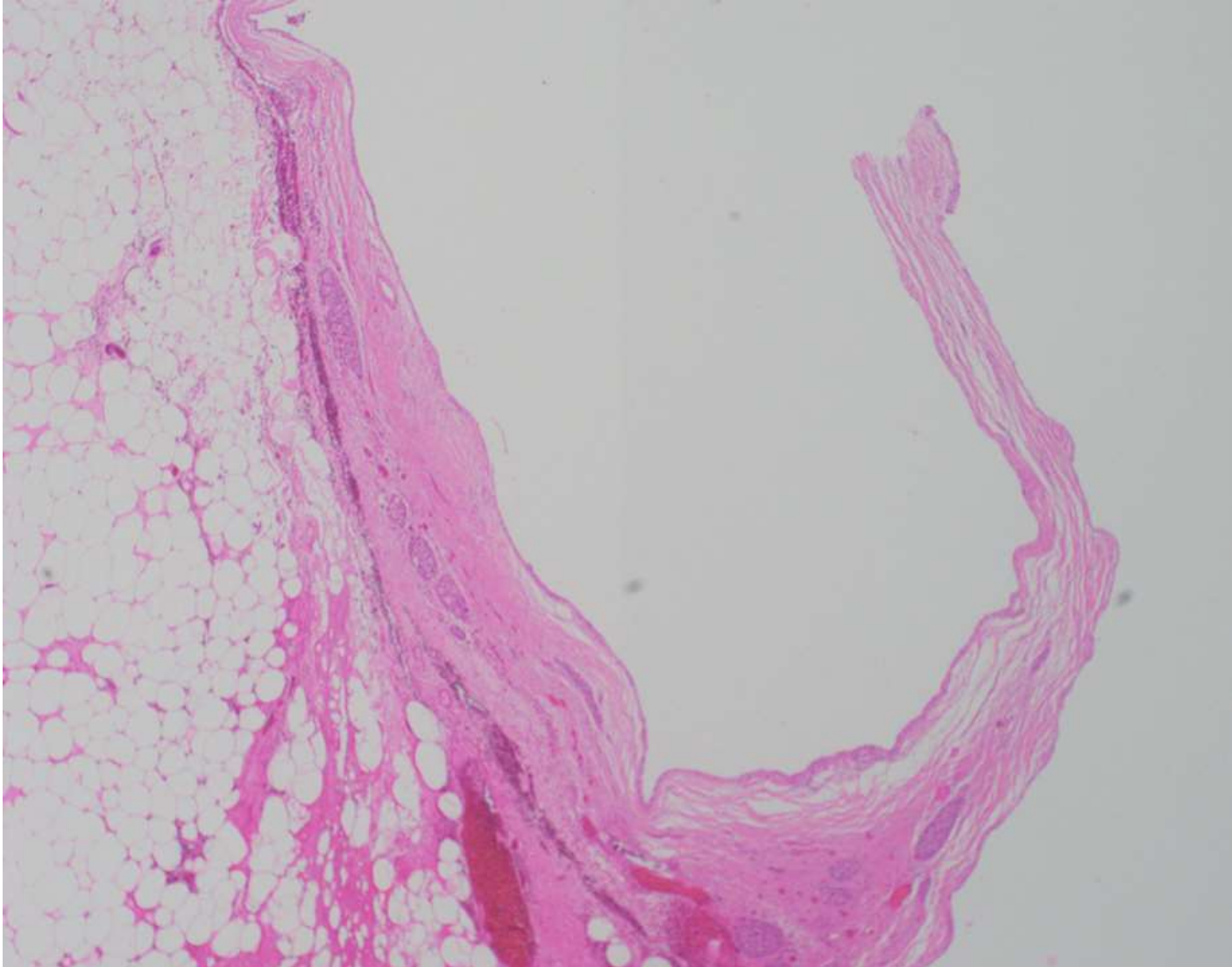

Serous Cystadenoma High power

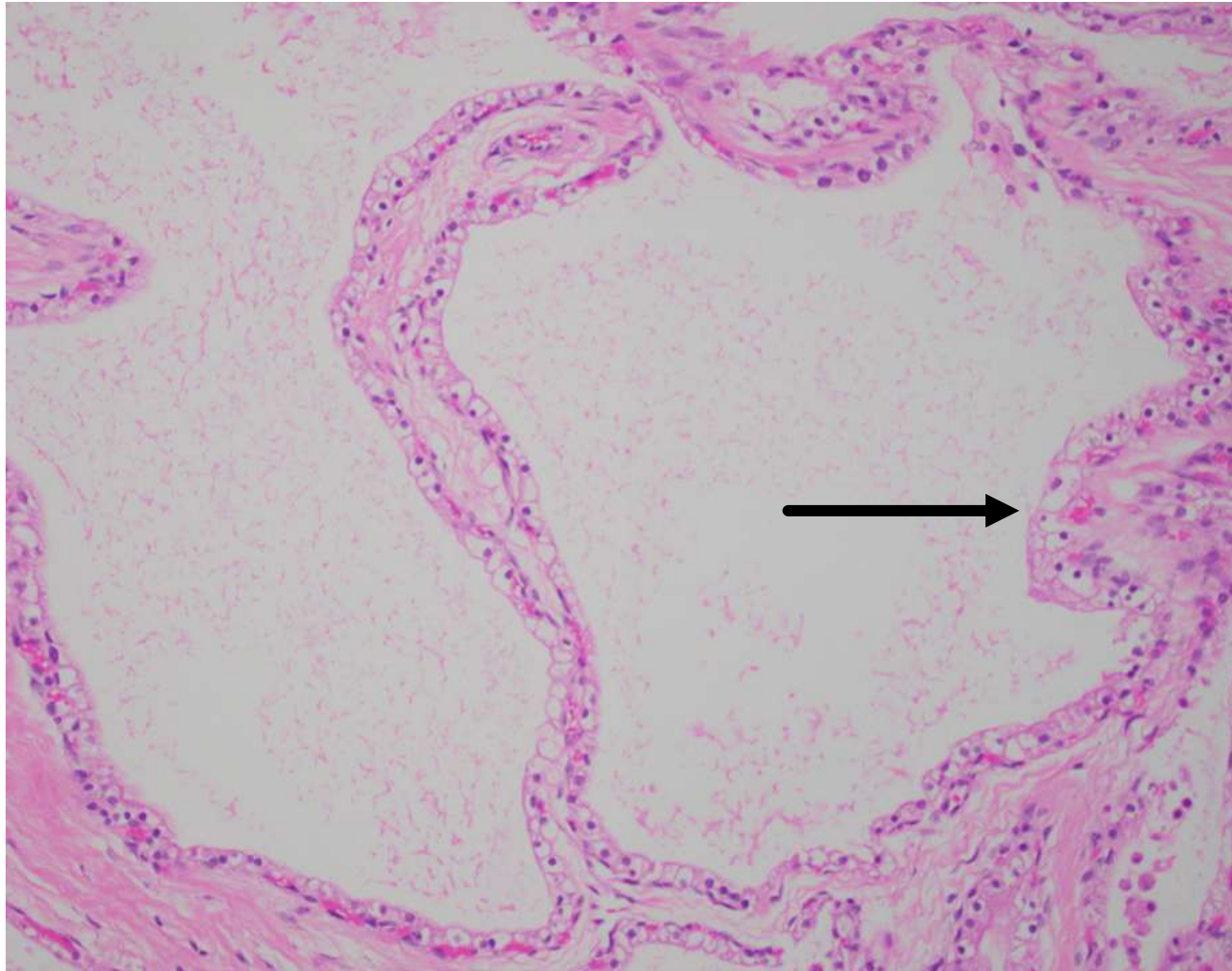

Pseudocyst Cytology

- Cytologic exam (from EUS-FNA) will show blood, inflammatory cells, and debris
- Cytology may also show yellow pigment, crystals
- Have elevated levels of amylase (usually >1K units per liter) in cyst fluid
- Cyst fluid does not have elevated carcinoembryonic antigen (CEA) levels greater than 200 ng/mL

Pseudocyst Cytology

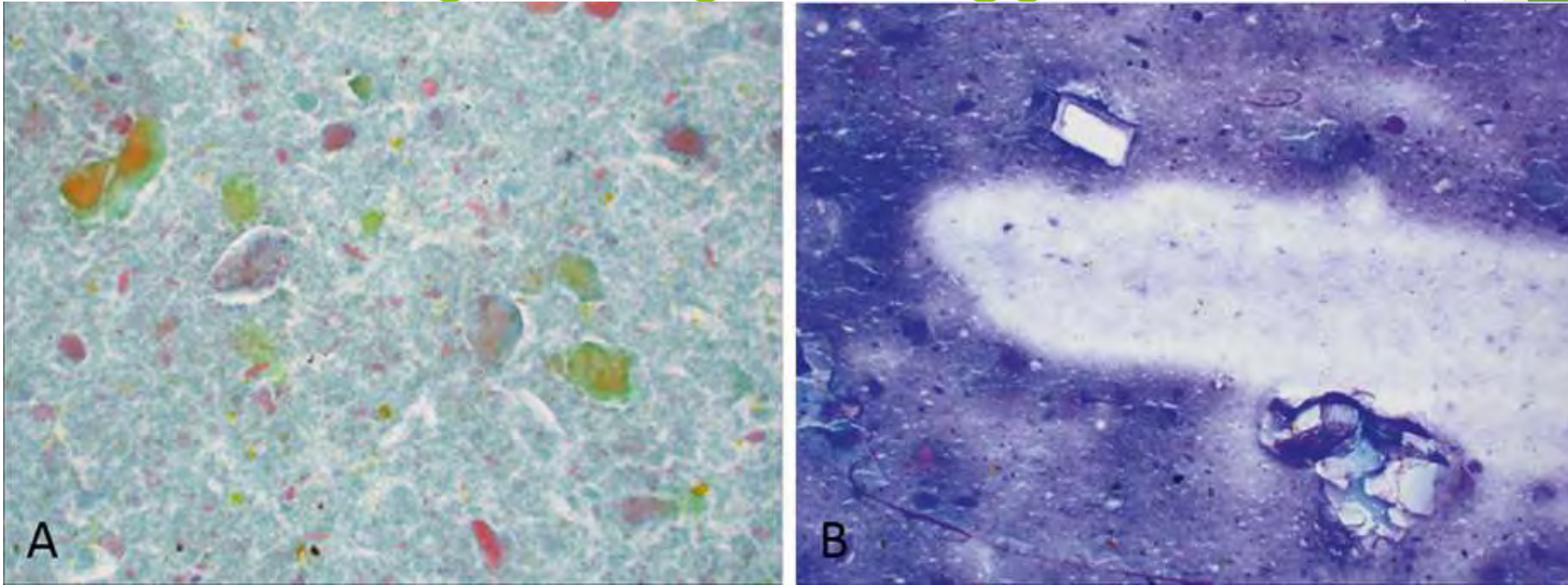

From Abdelkader et al. "Cystic Lesions of the Pancreas: Differential Diagnosis and Cytologic-Histologic Correlation. Arch Pathol Lab Med. 2019;144(1):47-61.

Pseudocyst
Surgical Pathology

Grossly see a unilocular cyst with a thick fibrotic wall

Under the microscope --> lacks an epithelial lining, thus a pseudocyst

Cyst wall lined by granulation tissue

Background pancreas (if present): acute or chronic pancreatitis

Pseudocyst

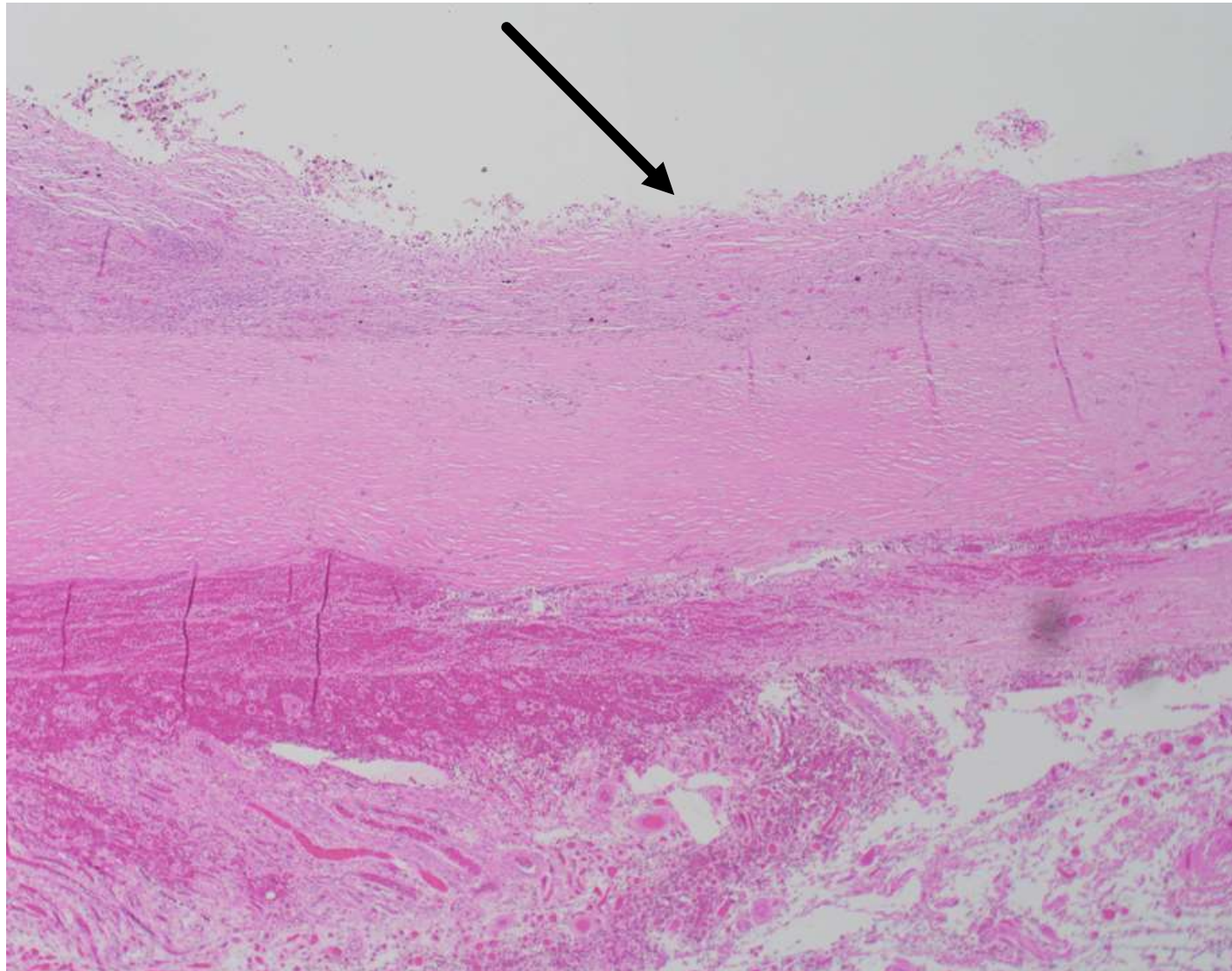

Pseudocyst

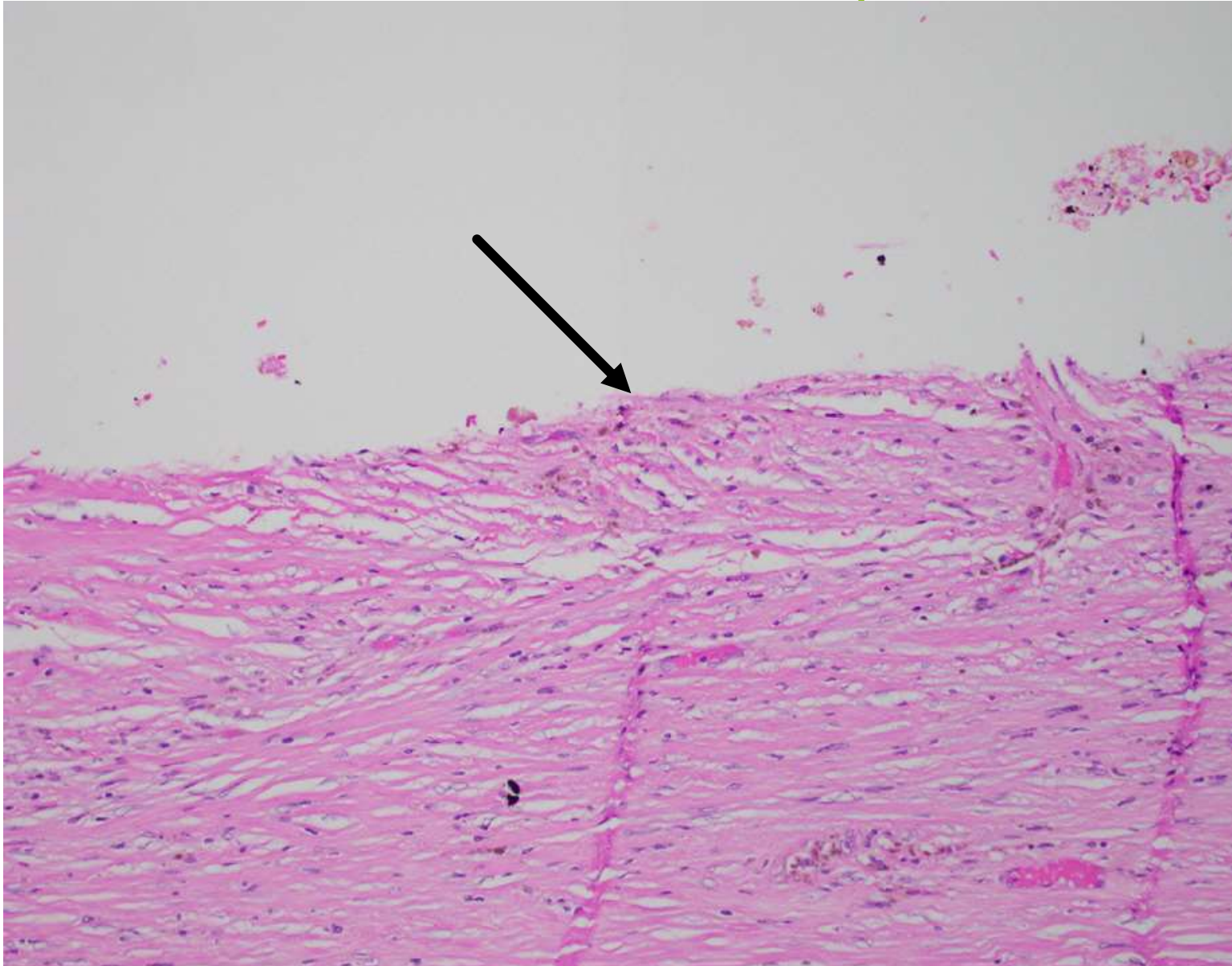

Pseudocyst

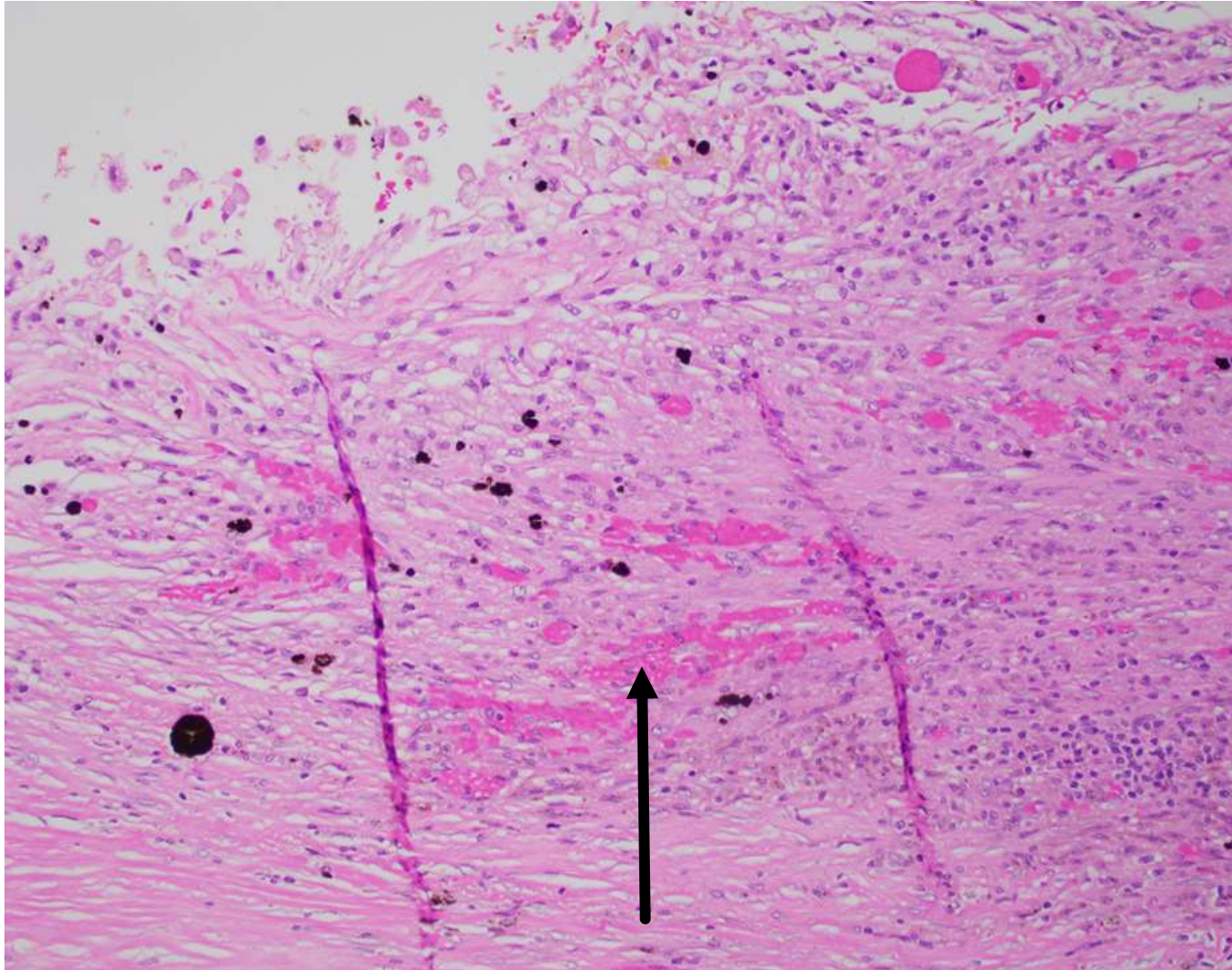

Solid Pseudopapillary Neoplasm Cytology

EUS-FNA cytology: Hypercellular smear

Papillary-like structures and a myxoid-like matrix

Monomorphic cuboidal cells, sometimes with grooves

Solid Pseudopapillary Neoplasm Cytology

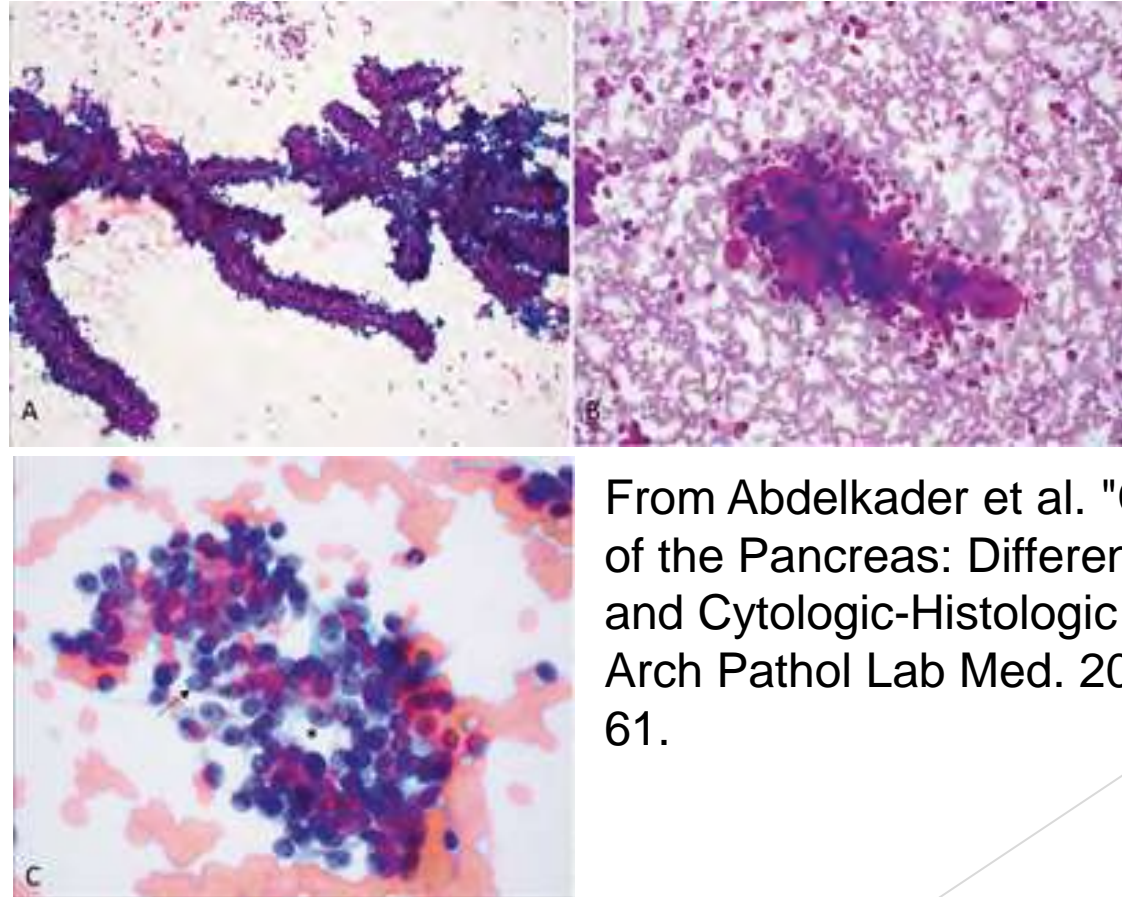

From Abdelkader et al. "Cystic Lesions of the Pancreas: Differential Diagnosis and Cytologic-Histologic Correlation. Arch Pathol Lab Med. 2019;144(1):47-61.

Solid Pseudopapillary Neoplasm Surgical Pathology

Solid neoplasm growth with cells surrounding blood vessels intact

Degeneration of cells farther away from blood vessels

Bland/uniform round cells

Nuclear grooves

Positive nuclear staining for beta-catenin

Molecular: Mutations in *CTNNB1*

Solid Pseudopapillary Neoplasm Cystic Degeneration

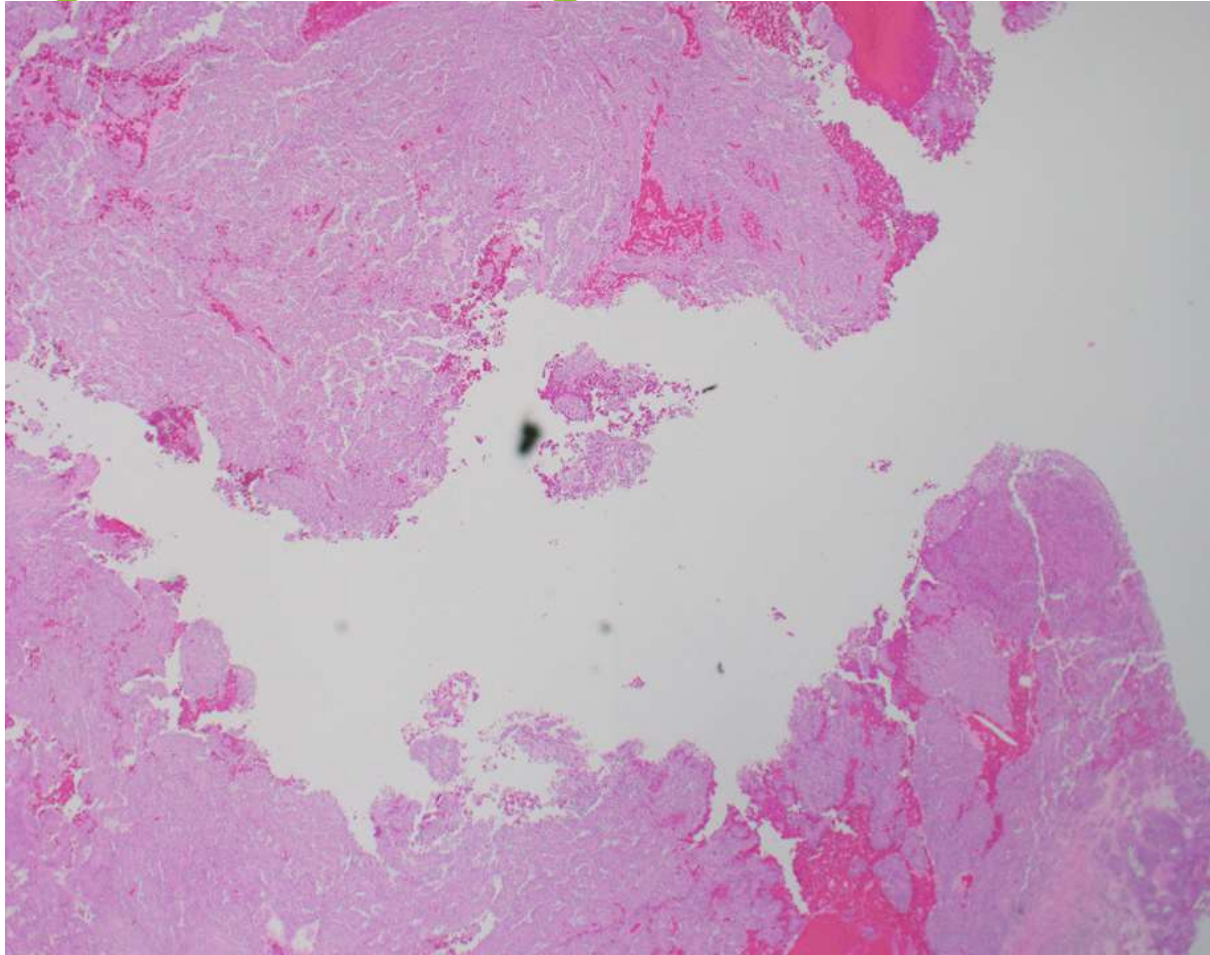

SPN
Pseudopapillary Growth

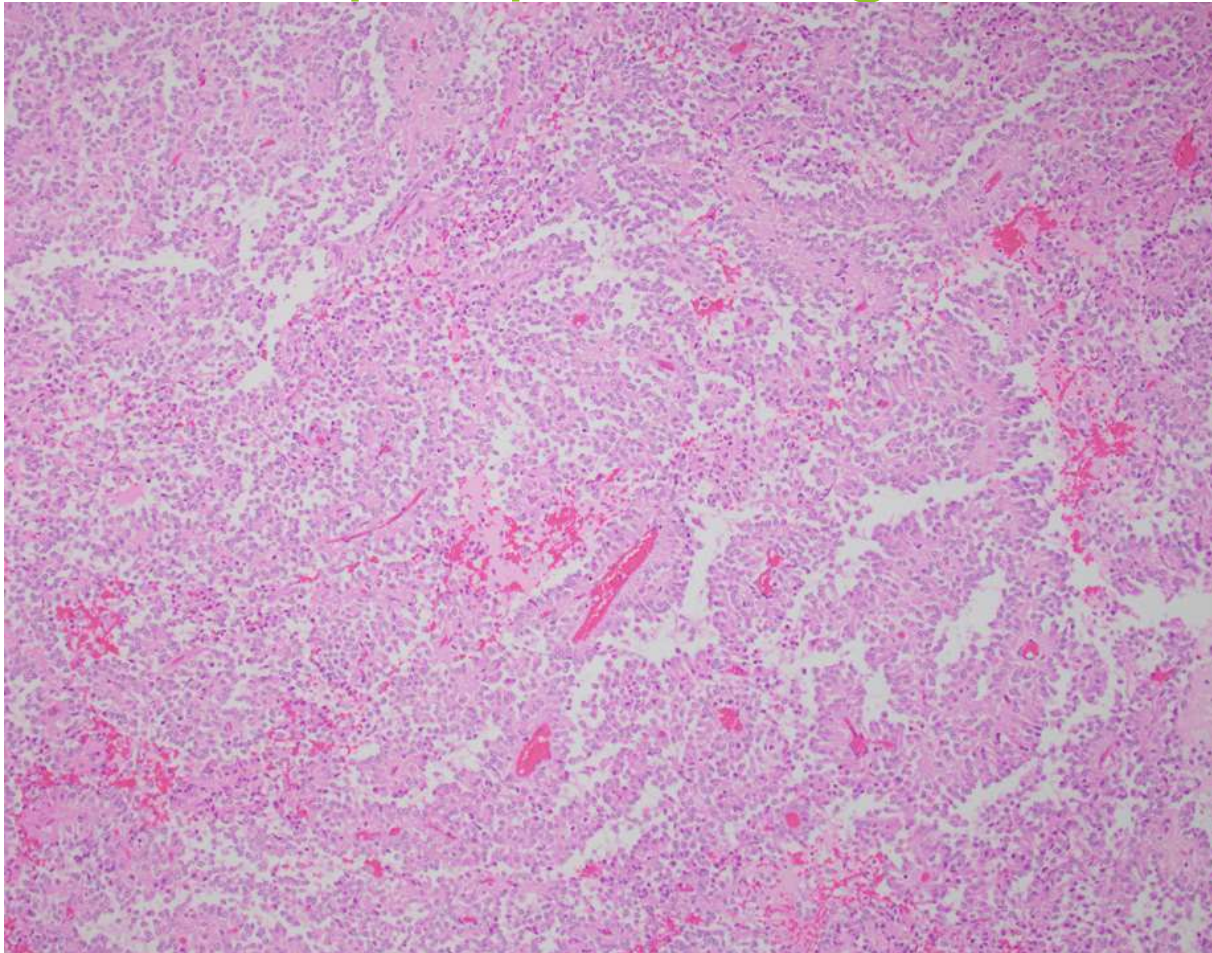

SPN-Bland cells with grooves

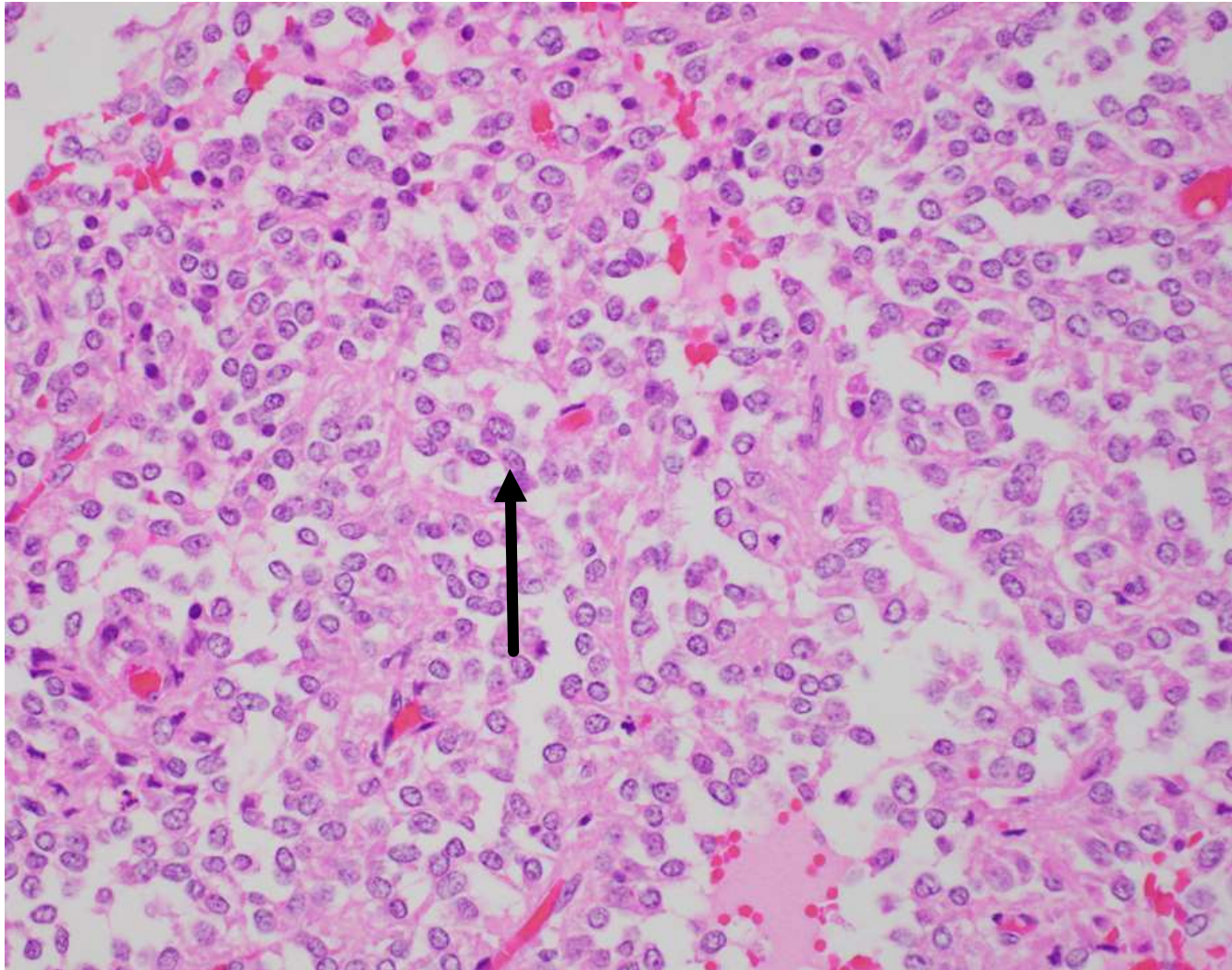

SPN
Nuclear beta-catenin staining

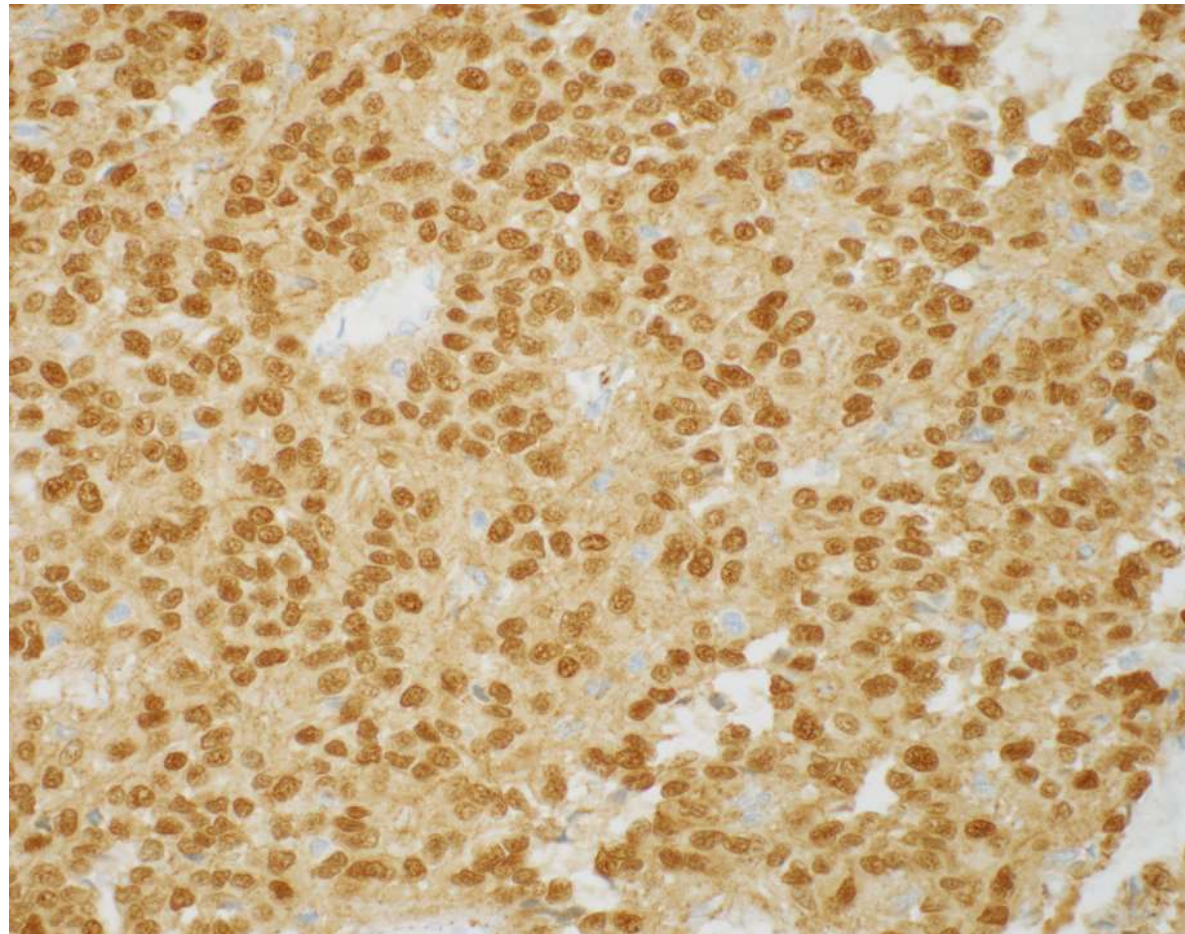

Neuroendocrine tumors (NET or PanNET) Cytology

Low power microscopic examination shows loosely packed clusters of cells with plasmacytoid features

Cells are monotonous (uniform)

Fine (salt and pepper) chromatin

PanNET Cytology

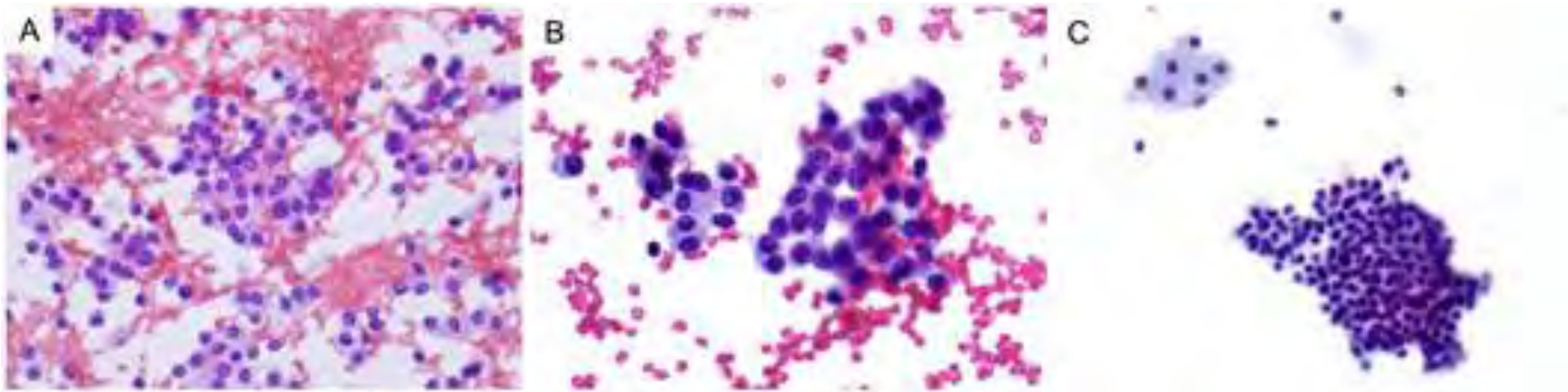

Sigel CS. "Advances in the cytologic diagnosis of gastroenteropancreatic neuroendocrine neoplasms."Cancer Cytopathology, Volume: 126, Issue: 12, Pages: 980-991.

PanNET
Surgical Pathology

Solid growth, sometimes with cystic degeneration

Cells are monotonous and grow in ribbons/nests

Fine (salt and pepper) chromatin

Tumors are graded by mitotic count, Ki-67

Molecular: Mutations in MEN1, LOH

Cystic PanNET

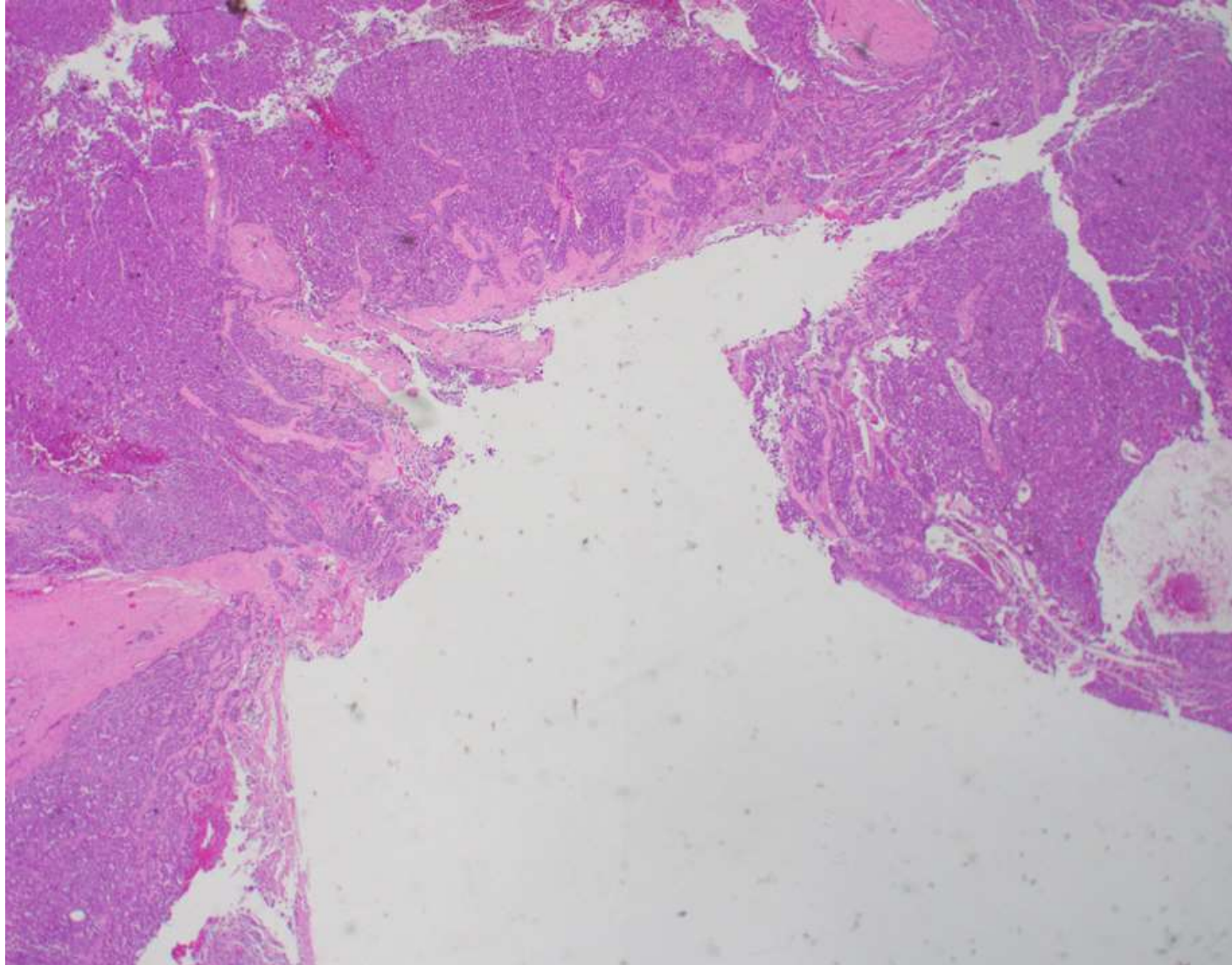

Cystic PanNET-Ribbon-like growth

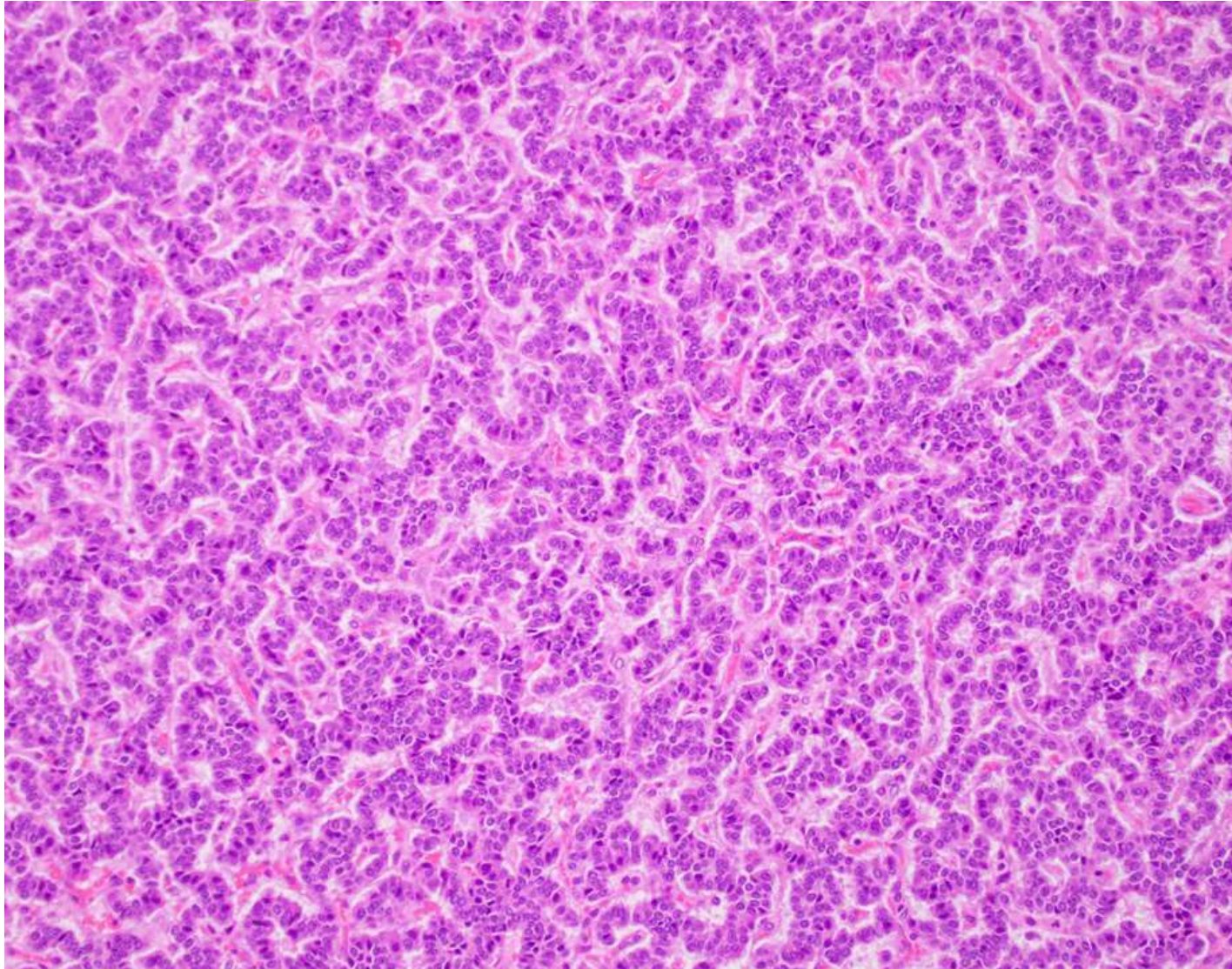

Cystic PanNET
Monomorphic cells

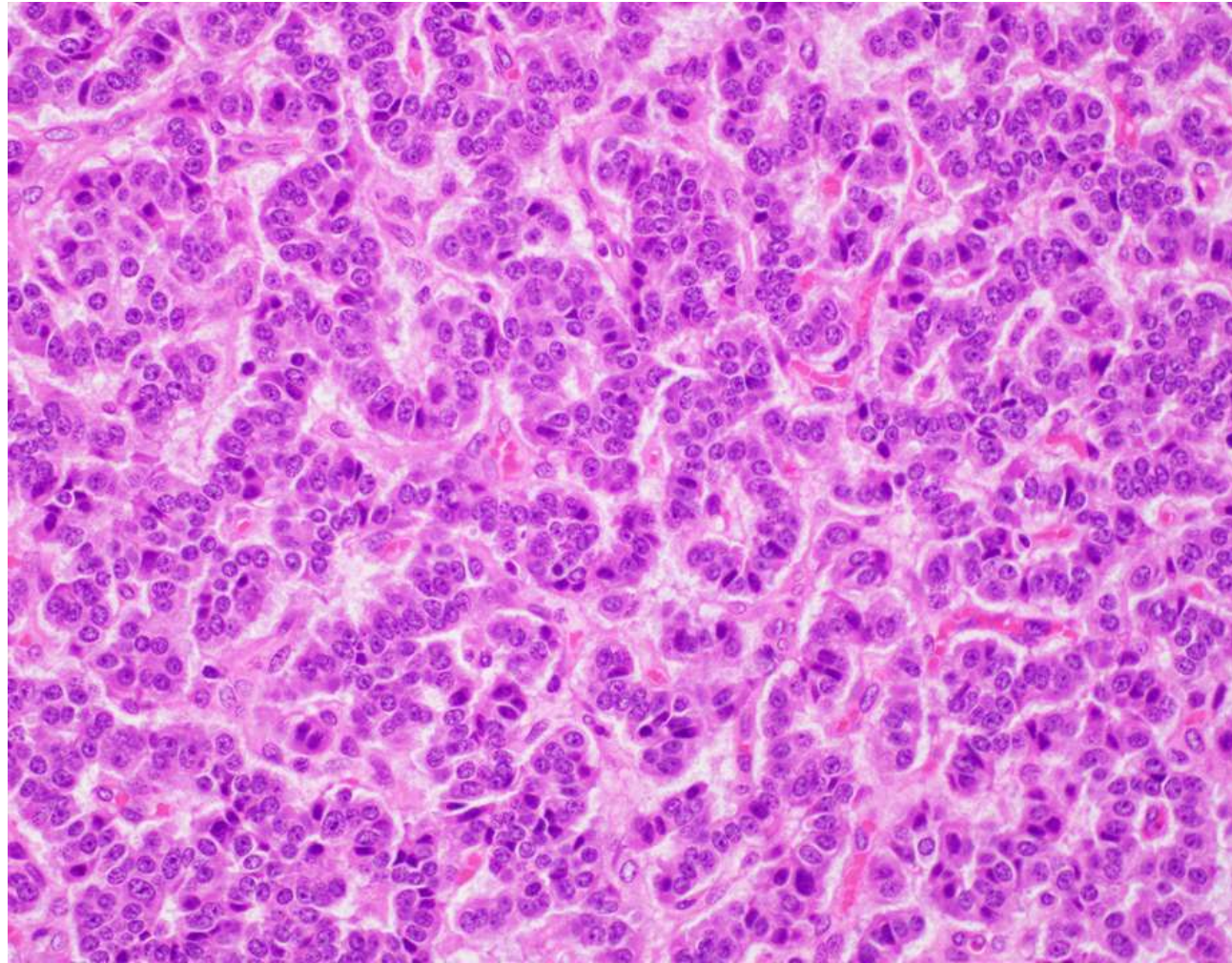

Cystic PanNET- Chromogranin A

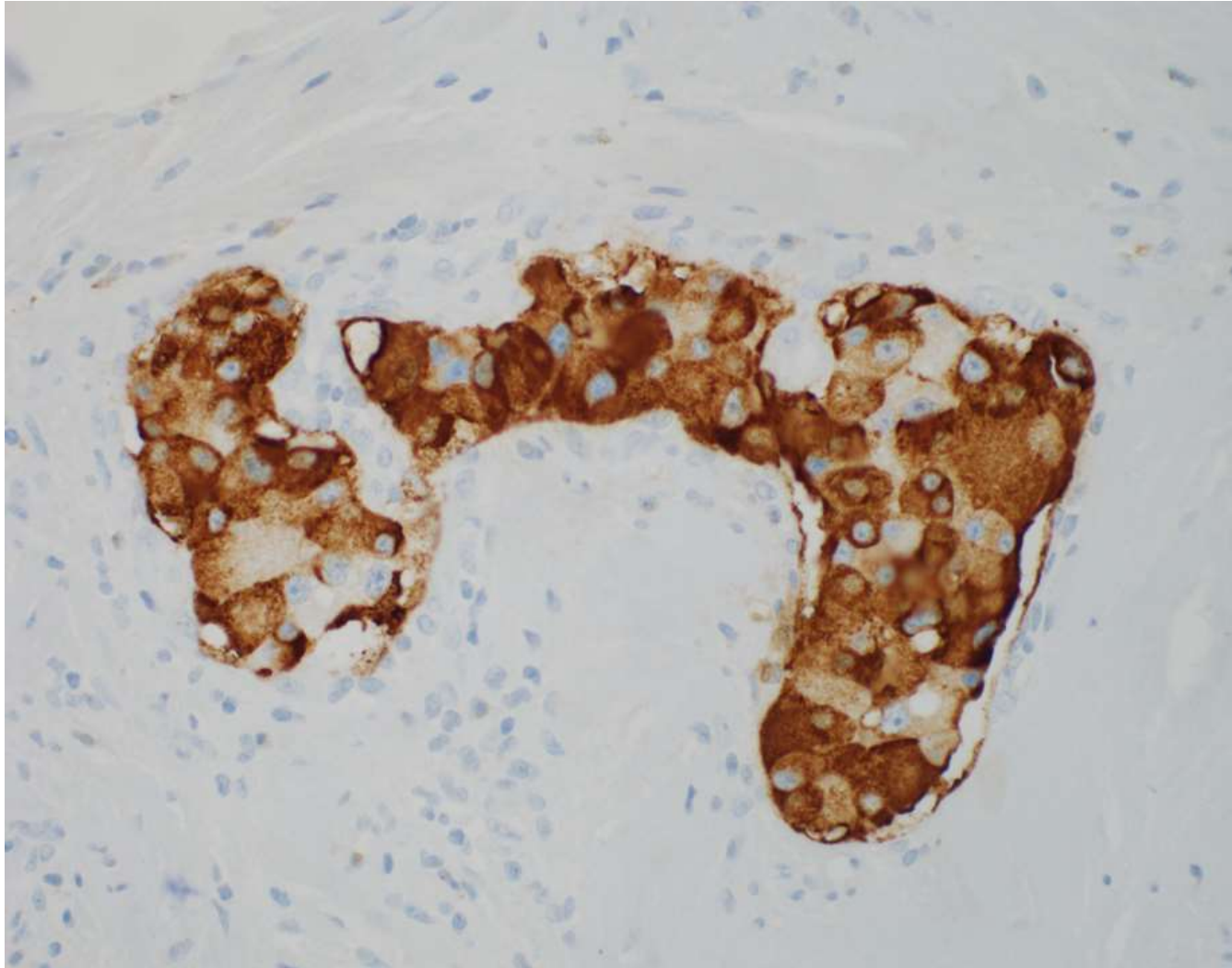

Prospective, Multi-Institutional, Real-Time Next-Generation Sequencing of Pancreatic Cyst Fluid Reveals Diverse Genomic Alterations That Improve the Clinical Management of Pancreatic Cysts

Alessandro Paniccia, Patricio M. Polanco, Brian A. Boone, Abigail I. Wald, Kevin McGrath, Randall E. Brand, Asif Khalid, Nisa Kubiliun, Anne Marie O'Broin-Lennon, Walter G. Park, Jason Klapman, Benjamin Tharian, Sumant Inamdar, Kenneth Fasanella, John Nasr, Jennifer Chennat, Rohit Das, John DeWitt, Jeffrey J. Easler, Benjamin Bick, Harkirat Singh, Kimberly J. Fairley, Savreet Sarkaria, Tarek Sawas, Wasseem Skef, Adam Slivka, Anna Tavakkoli, Shyam Thakkar, Victoria Kim, Hendrikus Dutch Vanderveldt, Allyson Richardson, Michael B. Wallace, Bhaumik Brahmbhatt, Megan Engels, Charles Gabbert, Mohannad Dugum, Samer El-Dika, Yasser Bhat, Sanjay Ramrakhiani, Gennadiy Bakis, Daniil Rolshud, Gordon Millspaugh, Thomas Tielleman, Carl Schmidt, John Mansour, Wallis Marsh, Melanie Ongchin, Barbara Centeno, Sara E. Monaco, N. Paul Ohori, Sigfred Lajara, Elizabeth D. Thompson, Ralph H. Hruban, Phoenix D. Bell, Katelyn Smith, Jennifer B. Permuth, Christopher Vandenbussche, Wayne Ernst, Maria Grupillo, Cihan Kaya, Melissa Hogg, Jin He, Christopher L. Wolfgang, Kenneth K. Lee, Herbert Zeh, Amer Zureikat, Marina N. Nikiforova, Aatur D. Singhi

Gastroenterology

DOI: 10.1053/j.gastro.2022.09.028

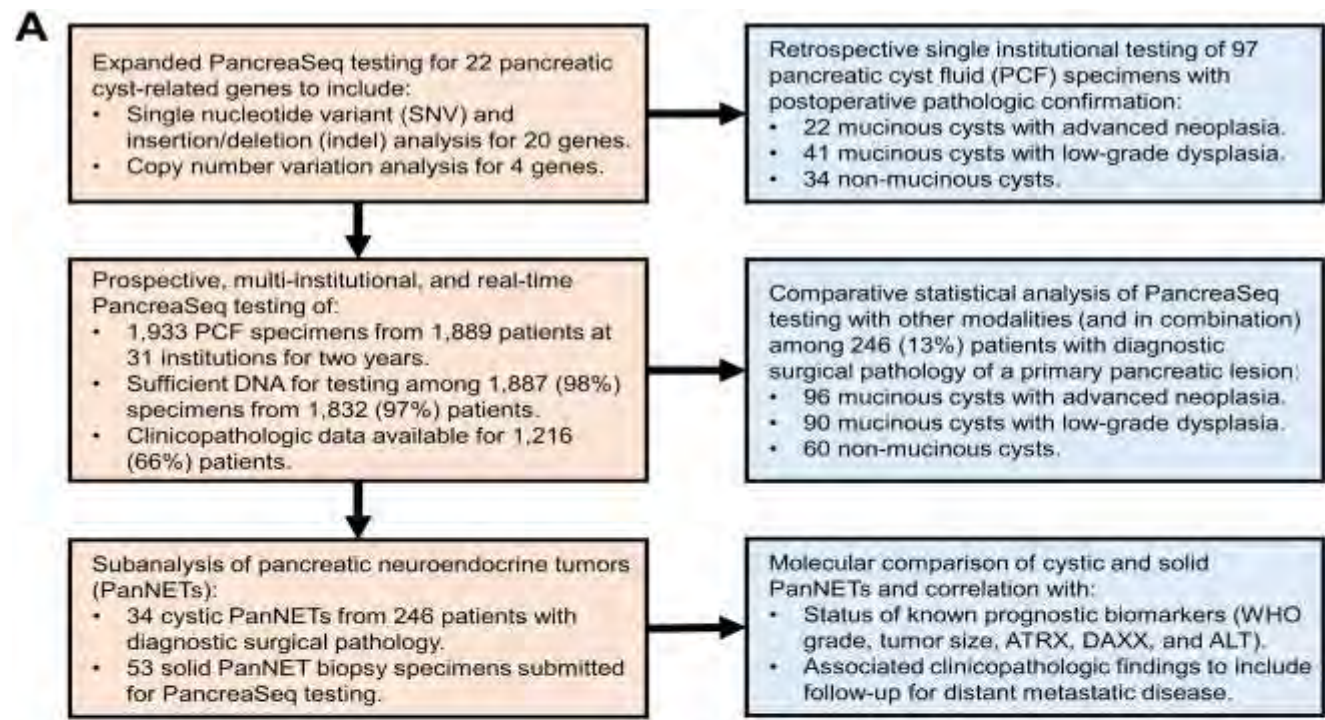

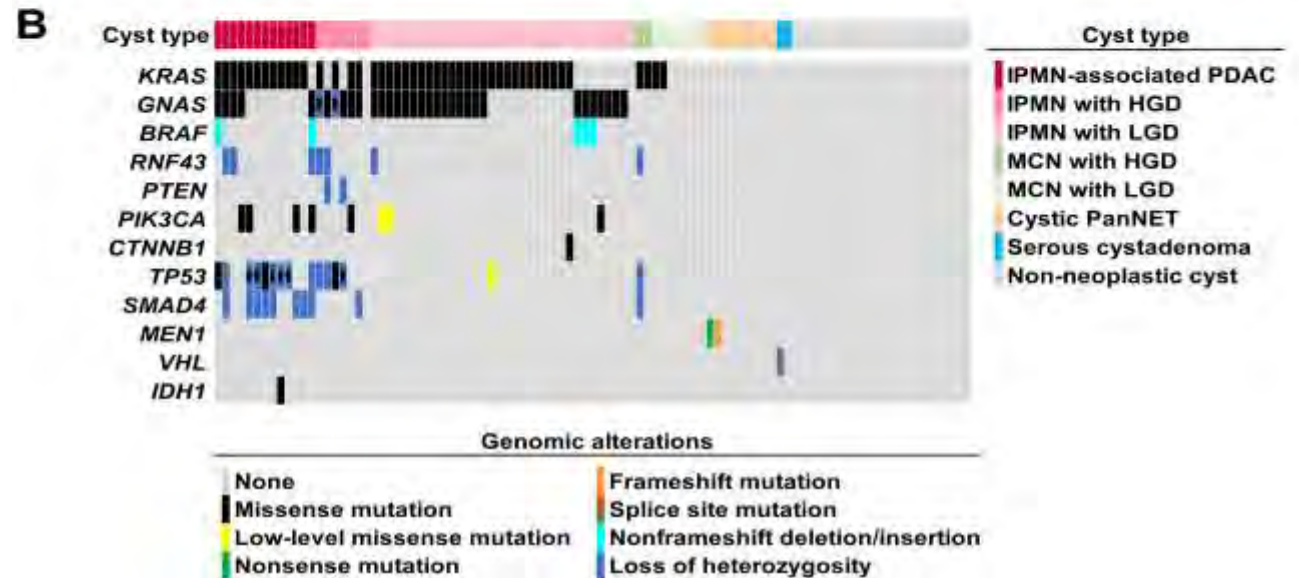

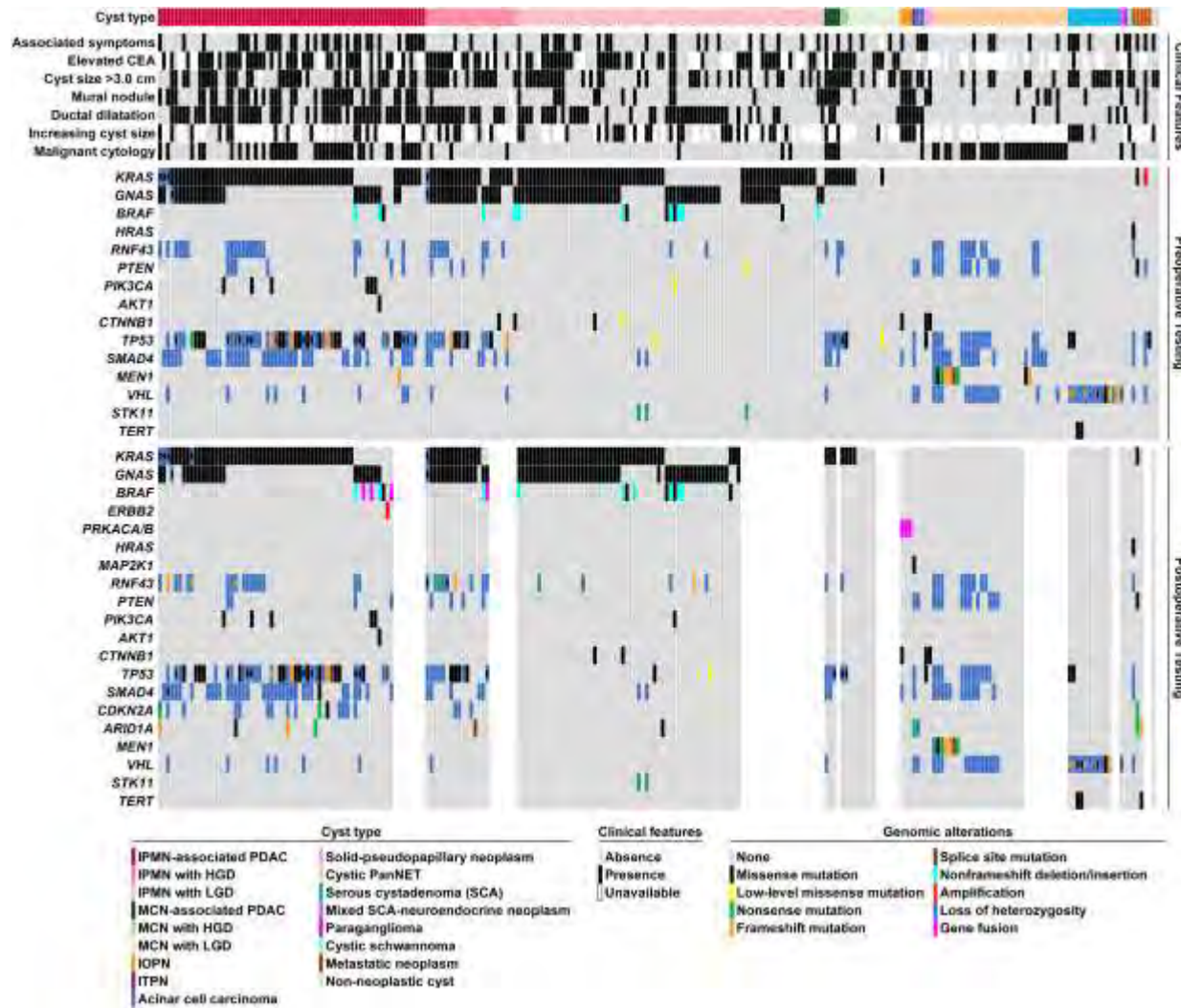

Gastroenterology 2023 Jan;164(1):117-133.

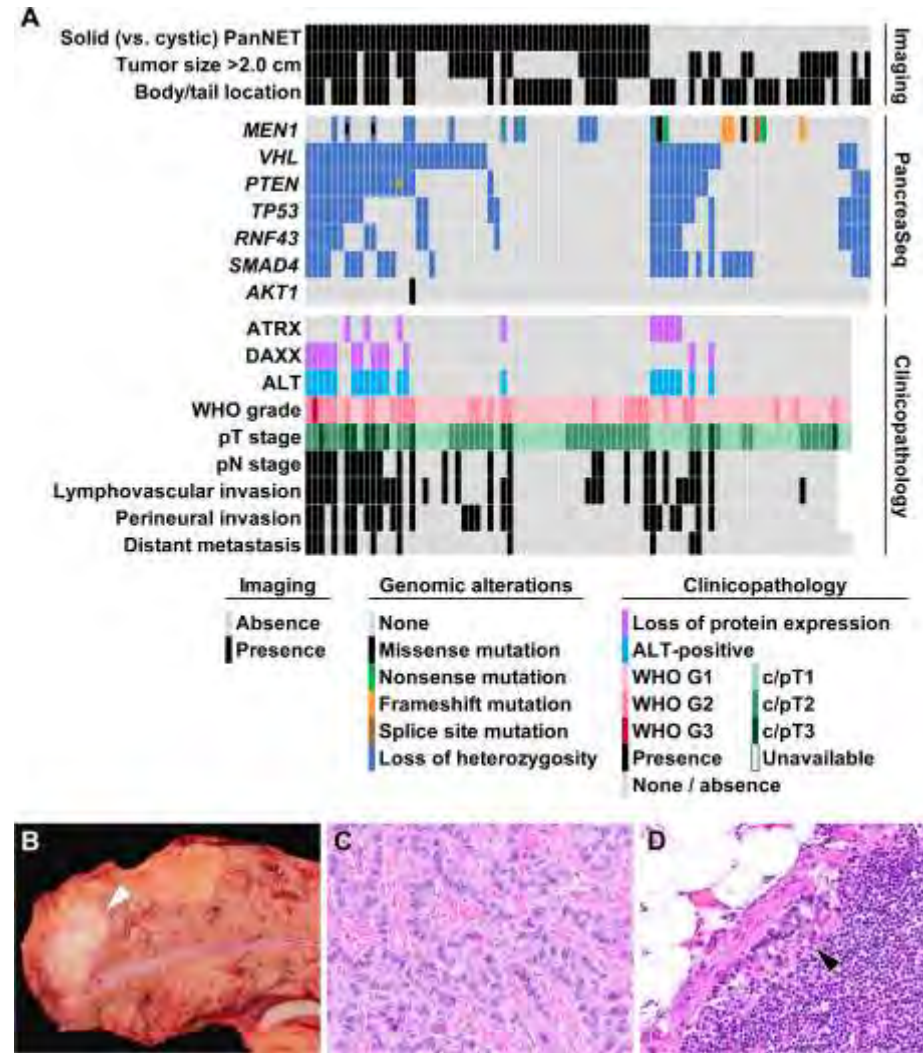

Gastroenterology 2023 Jan;164(1):117-133.

Gastroenterology 2023 Jan;164(1):117-133.

Gastroenterology 2023 Jan;164(1):117-133.

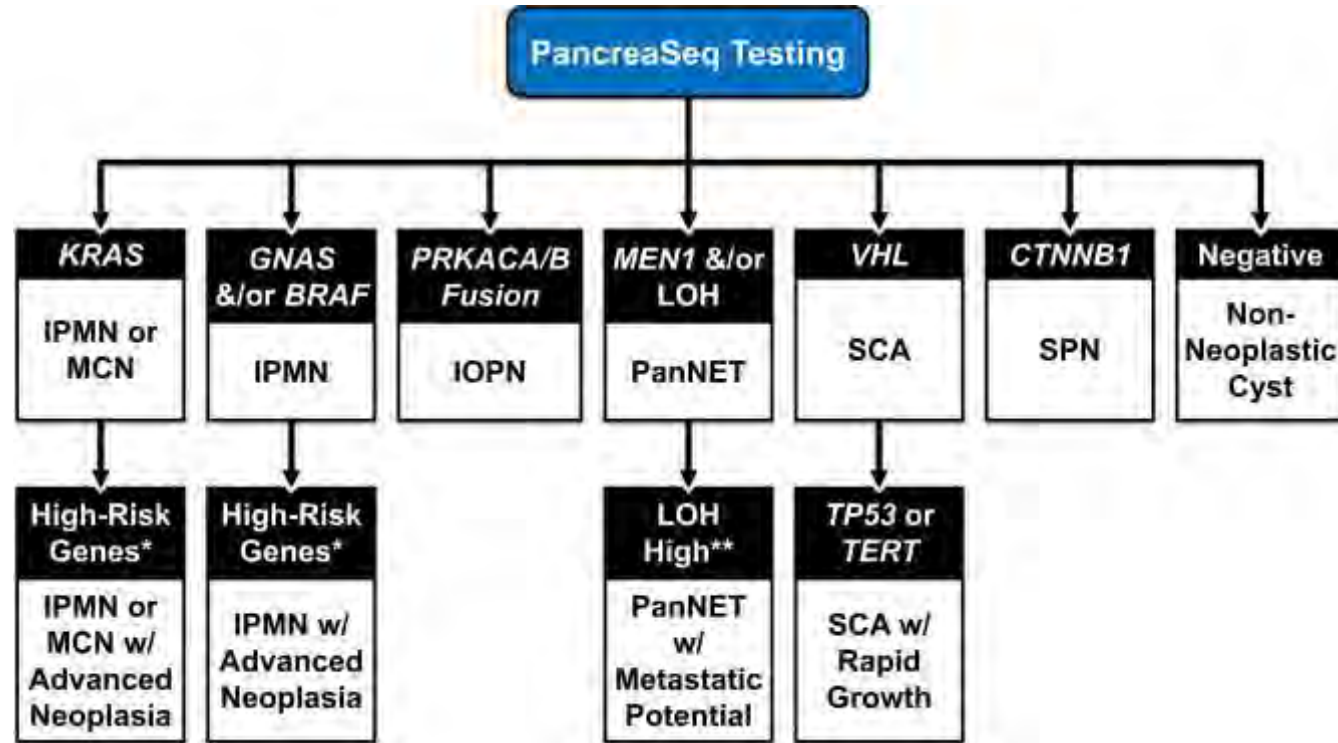

Findings of *Paniccia et al.* paper

- Prospective (over 1900 samples), multi-institutional study with 14% of cases having surgical pathology correlation (with repeat molecular), 50% of cases had clinical follow-up
- NGS (PancreaSeq) with cytopathologic evaluation had improved diagnostic performance (sensitivity, specificity, and PPV, NPV) compared to AGA or IAP/Fukuoka guidelines for the detection of mucinous cysts (IPMN and MCN) as well as the detection of advanced neoplasia

Summary

- PCLs are common and are a clinical conundrum
- Common cysts: Intraductal papillary mucinous neoplasm (IPMN), mucinous cystic neoplasm (MCN), serous cystadenoma (SCA), pseudocyst
- Uncommon cysts: Cystic pancreatic adenocarcinoma, Solid pseudopapillary neoplasm (SPN), cystic Neuroendocrine tumors (NET)
- Radiology (CT, MRI, MRCP) findings, Established guidelines (AGA IAP/Fukuoka), cyst fluid analysis, and cytology all currently play important roles in current management decision making
  - Growing role for NGS (molecular testing) to help inform decision making

Thank you!

References

- Gardner et al. “Pancreatic cyst prevalence and the risk of mucin-producing adenocarcinoma in US adults.” Am J Gastroenterol 2013; 108:1546-1550
- Lee et al. “Prevalence of incidental pancreatic cysts in the adult population on MR imaging.” Am J Gastroenterol 2010; 105:2079-2084
- Vege et al. “American Gastroenterological Association Institute Guideline on the Diagnosis and Management of Asymptomatic Neoplastic Pancreatic Cysts.” Gastroenterology 2015: 148:819-822
- Tanaka et a. “Revisions of international consensus Fukuoka guidelines for the management of IPMN of the pancreas.” Pancreatology 2017 Sep-Oct;17(5):738-753
- Abdelkader et al. "Cystic Lesions of the Pancreas: Differential Diagnosis and Cytologic-Histologic Correlation. Arch Pathol Lab Med. 2019;144(1):47-61
- Adsay et al. "Pathologic Evaluation and Reporting of Intraductal Papillary Mucinous Neoplasms of the Pancreas and Other Tumoral Intraepithelial Neoplasms of Pancreatobiliary Tract: Recommendations of Verona Consensus Meeting."Ann Surg. 2016 Jan;263(1):162-77
- Sigel CS. "Advances in the cytologic diagnosis of gastroenteropancreatic neuroendocrine neoplasms."Cancer Cytopathology, Volume: 126, Issue: 12, Pages: 980-991.
- Paniccia et al. “Prospective, Multi-Institutional, Real-Time Next-Generation Sequencing of Pancreatic Cyst Fluid Reveals Diverse Genomic Alterations That Improve the Clinical Management of Pancreatic Cysts.” Gastroenterology 2023 Jan;164(1):117-133